Netherlands The Journal of Medicine



Echinococcal disease Recurrent erysipelas ... Hyperglycaemia in nondiabetic patients with myocardial infarction Low-dose fondaparinux in suspected HIT

MARCH 2007, Vol. 65, No. 3, ISSN 0300-2977

VAN ZUIDEN COMMUNICATIONS

Netherlands The Journal of Medicine

MISSION STATEMENT

The mission of the journal is to serve the need of the internist to practice up-to-date medicine and to keep track with important issues in health care. With this purpose we publish editorials, original articles, reviews, controversies, consensus reports, papers on speciality training and medical education, book reviews and correspondence.

EDITORIAL INFORMATION

Editor in chief

Anton F.H. Stalenhoef, Radboud University Nijmegen Medical Centre, Department of General Internal Medicine, Nijmegen, the Netherlands

Associate editors

Joost P.H. Drenth, Nijmegen, the Netherlands Jack F.M. Wetzels, Nijmegen, the Netherlands Theo Thien, Nijmegen, the Netherlands

Editorial board

J.V. Bonventre, Massachusetts, USA H. Brunner, Nijmegen, the Netherlands J.J. Cornelissen, Rotterdam, the Netherlands S.A. Danner, Amsterdam, the Netherlands J.T. van Dissel, Leiden, the Netherlands J.P. Droz, Lyon, France R.O.B. Gans, Groningen, the Netherlands A.R.J. Girbes, Amsterdam, the Netherlands D.E. Grobbee, Utrecht, the Netherlands D.L. Kastner, Bethesda, USA R.B.M. Landewé, Maastricht, the Netherlands M.M. Levi, Amsterdam, the Netherlands B. Lipsky, Seattle, USA R.L.J.F. Loffeld, Zaandam, the Netherlands
Ph. Mackowiak, Baltimore, USA
J.W.M. van der Meer, Nijmegen, the Netherlands
G. Parati, Milan, Italy
A.J. Rabelink, Leiden, the Netherlands
D.J. Rader, Philadelphia, USA
J.A. Romijn, Leiden, the Netherlands
J.L.C.M. van Saase, Rotterdam, the Netherlands
P. Speelman, Amsterdam, the Netherlands
C.D.A. Stehouwer, Maastricht, the Netherlands
E. van der Wall, Utrecht, the Netherlands
R.G.J. Westendorp, Leiden, the Netherlands

Editorial office 'The Netherlands Journal of Medicine' Geeralien Derksen-Willemsen Radboud University Nijmegen Medical Centre Department of General Internal Medicine 463 PO Box 9101, 6500 HB Nijmegen The Netherlands Tel.: +31 (0)24-361 04 59 Fax: +31 (0)24-354 17 34 E-mail: g.derksen@aig.umcn.nl http://mc.manuscriptcentral.com/nethjmed

CITED IN

Biosis database; embase/excerpta medica; index medicus (medline) science citation index, science citation index expanded, isi alerting services, medical documentation services, current contents/clinical medicine, PubMed.



Contents

FDITORIAL

Treatment of cystic echinococcosis: a combination of general goals and rules, individual decisions and indications D.A. Vuitton, H. Wen	86
REVIEW	
Recurrent erysipelas despite antibiotic prophylaxis: an analysis from case studies	89
J.B. Koster, B.J. Kullberg, J.W.M. van der Meer	
ORIGINAL ARTICLES	
Glucose dysregulation in nondiabetic patients with ST-elevation myocardial infarction: acute and chronic glucose dysregulation in STEMI	95
S. Rasoul, J.P. Ottervanger, H.J.G. Bilo, J.R. Timmer, A.W.J. van 't Hof, J.H.E. Dambrink, L.D. Dikkeschei, J.C.A. Hoorntje, M.J. de Boer, F. Zijlstra	
Low-dose fondaparinux in suspected heparin-induced thrombocytopenia in the critically ill	101
J.P.J. Wester, A. Leyte, H.M. Oudemans-van Straaten, R.J. Bosman, J.I. van der Spoel, E.A.F. Haak, L. Porcelijn, D.F. Zandstra	
CASE REPORTS	
Embolisation of hydatid cysts in the pulmonary artery presenting with haemoptysis	109
O.K. Aribas, F. Kanat, E. Turk-Aribas, I. Erayman, T. Yuksek	
Intact germinal layer of liver hydatid cysts removed after administration of albendazole	112
A. Manouras, M. Genetzakis, E.E. Lagoudianakis, A. Papadima, C. Triantafillou, P.V. Kekis, K. Filis, V. Katergiannakis	
Ruptured hydatid cyst following minimal trauma and few signs on presentation	117
B. Gulalp, Z. Koseoglu, N. Toprak, S. Satar, A. Sebe, Y. Gokel, G. Sakman, O. Karcioglu	
PHOTO QUIZ	
Abdominal pain in a veterinarian with cysts in the liver	119
P. Chalupa, M. Holub, M. Kašpar	2
Answer to photo quiz	120
MONTHY NJM ONLINE HITLIST	
For all articles published in December 2006	123

Cover Polymer print by Caroline Koenders. For details about the artist, her work and how to order, see elsewher in this journal.

Copyright © 2007 Van Zuiden Communications B.V. All right reserved. Except as outlined below, no part of thi publication may be reproduced, stored in a retrieva system or transmitted in any form or by any means electronic, mechanical, photocopying, recording c otherwise, without prior written permission of th publisher. Permission may be sought directly from Va Zuiden Communications B.V.

Photocopying

Photocopying Single photocopies of single articles may be mad for personal use as allowed by national copyrigh laws. Permission of the publisher and payment of fee is required for all other photocopying, includin multiple or systematic copying, copying for advertisin or promotional purposes, resale, and all forms of document delivery. Special rates are available for educational institutions that wish to make photocopie for non-profit educational classroom use.

Derivative works

Derivative works Subscribers may reproduce tables of contents of prepare lists of articles including abstracts for intern circulation within their institutions. Permission of the publisher is required for reale or distributio outside the institution. Permission of the publisher also required for all other derivative works, includir compilations and translations.

Electronic storage Permission of the publisher is required to store or us electronically any material contained in this journa including any article or part of an article.

Responsibility No responsibility is assumed by the publisher for an injury and/or damage to persons or property as matter of product liability, negligence or otherwise, or from any use or operation of any methods, product instructions or ideas contained in the material hereit Because of the rapid advances in the medical science independent verification of diagnoses and drug dosage is advised.

is advised. Although all advertising material is expected conform to ethical (medical) standards, inclusion this publication does not constitute a guarantee endorsement of the quality or value of such product of the claims made of it by its manufacturer.

Subscriptions General information An annual subscription to The Netherlands Journa of Medicine (ISSN 0300-2977) consists of 11 issues Issues within Europe are sent by standard mail an outside Europe by air delivery. Cancellations shoul be made, in writing, at least two months before th end of the year.

Subscription fee The annual subscription fee within Europe is \in 65 for the USA \in 665 and for the rest of the worl \in 765. Subscriptions are accepted on a prepaid bas only and are entered on a calendar year basis.

Payment method

Payment method Please make your check payable to Van Zuide Communications B.V., PO Box 2122, 2400 CC Alphe aan den Rijn, the Netherlands or you can transfe the fee to ING Bank, account number 67.89.1 0.872 Castellumstraat 1, Alphen aan den Rijn, the Netherlands swift-code: ING BNL 2A. Do not forget to mention th complete delivery address of the Journal.

Claims Claims for missing issues should be made within tw months of the date of dispatch. Missing issues will b mailed without charge. Issues claimed beyond the two month limit must be prepaid at back copy rates.

Orders, preprints, advertising, changes in address, author or general enquiries Please contact the publisher.

Van Zuiden Communications B.V.

PO Box 2122 2400 CC Alphen aan den Rijn The Netherlands Tel.: +31 (0)172-47 61 91 Fax: +31 (0)172-47 18 82 E-mail: njm@zuidencomm.nl Internet: www.njm-online.nl

Treatment of cystic echinococcosis: a combination of general goals and rules, individual decisions and indications

D.A. Vuitton^{1*}, H. Wen²

¹WHO Collaborating Centre on Prevention and Treatment of Human Echinococcosis, University Hospital and University of Franche-Comté, Place Saint Jacques, F-25030 Besançon, France, ²Xinjiang Key-Lab for Hydatidology Research, Xinjiang Medical University and 1st Teaching Hospital, Urumqi, PR China, ^{*}corresponding author.

The four papers published in this issue of the Netherlands Journal of Medicine on cases of cystic echinococcosis (CE) 1-4 remind us of several important points: 1) CE/hydatid disease, due to the larval development of Echinococcus granulosus, is less benign than often claimed; 2) its surgical treatment may be at the origin of dissemination and complications; 3) CE should be evoked for a variety of presenting signs and symptoms when the patient comes from an endemic area; 4) the treatment of CE complications needs to adapt the individual condition of the patient while following general rules that aim at removing or inactivating the parasitic cysts and preventing parasite recurrence.57 Both clinical cases of CE presentation, with aching hands and urticaria in an 18-year-old girl,4 and with gastrointestinal symptoms in a Kyrgyz 44-year-old veterinarian,² well illustrate the variety of presenting signs and symptoms. The observation of a quite unusual hydatid cyst location with complete obstruction of the pulmonary artery and destruction of the lung¹ fully supports both the risk of surgery and the usefulness of an appropriate surgical procedure combined with chemotherapy to treat CE complications. It is likely that the first surgical operation on the liver cyst was responsible for the pulmonary embolism. A description of the first operation (type of operation, possible mistakes) could have explained the occurrence of protoscolex and/or cyst fragment migration from the hepatic veins to the pulmonary arteries through the cardiac right cavities.

Surgery has long been considered the only treatment for all cases of hydatid cysts. In 1996, treatment guidelines published by the WHO-Informal Working Group on Echinococcosis (IWGE) stated that the therapeutic strategy should consider combined or alternative treatments.⁸ Since then, results of long-term evaluation have been made available and updated guidelines are currently being discussed by the WHO-IWGE and should be published soon. There are very few available controlled trials designed to assess CE treatment. A recent meta-analysis aimed at finding 'evidence-based' answers to the main questions about treatment strategy in cystic echinococcosis.9 The main results, graded according to the Cochrane system, were as follows: 1) chemotherapy is not the ideal treatment for uncomplicated hydatid cysts of the liver when used alone; 2) the level of evidence is too low to help decide between radical or conservative treatment; 3) omentoplasty associated with radical or conservative treatment is efficient in preventing deep abscesses; 4) drug treatment associated with surgery requires further studies; 5) the laparoscopic approach is safe; 6) percutaneous drainage associated with albendazole therapy is safe and efficient in selected patients; 7) the level of evidence is low concerning treatment of complicated cysts. Thus, several key questions regarding CE treatment are obviouly not answered.

The objective of surgery is to remove parasitic cysts and fluid completely, a major advantage compared with other types of treatment. However, when discussing surgery regard should be given to cyst location in the liver, lung and/or other organs, number of cysts, presence of other cysts in other organs, anatomical/clinical complications, clinical status of the patient, but also surgical facilities, expertise of the surgical team and quality of follow-up.8 Controversies still exist about the preferred operating technique. Many operations and variants have been published.5-7,10-13 Hepatic resection is usually only recommended for central cysts of a left lateral segment. Liver transplantation has been exceptionally performed in patients with acute Budd-Chiari syndrome and secondary biliary cirrhosis.14 Various types of cystectomy, with or without pericystectomy, permit the complete removal of the parasite. A modified technique of endocystectomy vs

pericystectomy has recently been evaluated in one of the very rare randomly controlled surgical trials which showed the advantage of the former for cysts ≤ 8 cm in diameter.¹⁵ Total subadventitial cystectomy has also recently been proposed to excise the laminated membrane intact, by following the virtual gap which exists between the inner and outer fibrous layer surrounding the cyst.¹⁶ Such a procedure might have prevented entry of parasitic material into hepatic veins in the case described by Aribas et al.¹ In order to avoid spillage of the cyst content, the peritoneal cavity must be carefully protected and the cyst content and germinal layer sterilised by protoscolicides: 3% hydrogen peroxyde, 80 to 95% alcohol, 15 to 20% saline solution, 0.15 chlorhexidine/1.5% cetrimide and/or 10% polyvinyl pirrolidone iodine.17 Formalin and >20% hypertonic saline should not be used because of the risk of sclerosing cholangitis. Despite the high number of hydatid cysts surgically removed worldwide, few large reviews of surgical cases with a significant follow-up are available, and the number of recurrences is generally underestimated. It ranges from 2 to 25%, depending on the size, location, number, or peroperative rupture of the cysts, as well as expertise of the surgical team.11-13 The high number of repeated operations in a single patient in most of the published reports is indirect evidence for the frequency of recurrence; of course, the authors often stress that the first operation was performed 'elsewhere'. This emphasises the necessity of long-term follow-up.

Since 1986, Puncture Aspiration Injection Reaspiration (PAIR) has been proposed as an alternative to surgery.¹⁸ After percutaneous puncture under ultrasonographic guidance, a complete aspiration is performed; the residual cavity is then filled with a protoscolicide, usually ethanol, reaspired 10 minutes later. Detailed practical guidelines have been published after a careful evaluation of the technique by the WHO-IWGE.19 Long-term follow-up of patients is now available.20,21 A meta-analysis has established the efficiency, safety and usefulness of the procedure in selected indications.22 A very limited number of anaphylactic shocks and secondary dissemination, lower than after surgery in most series, have been reported.10 PAIR can be proposed for type CE1, and selected cases among CE2, and CE3 cysts according to WHO classification.23 It is contraindicated if there is a communication between the cyst and the biliary tree. Deep location in the liver is not, per se, a contraindication to PAIR since in such cases surgical dissection of the cyst is difficult and may lead to peroperative parasitic embolism in the vessels or damage to the bile ducts. Drainage may be associated with PAIR in large cysts.21 To treat cysts with numerous daughter cysts, a PAIR-like technique using larger tubes and vacuum aspiration through a small surgical incision was first described in a huge series of cases in western China;²⁴ similar procedures have then

been published in European countries.^{25,26} Laparoscopic treatment of the cysts is also feasible but, however, more frequently associated with spillage and recurrence.²⁷

Treatment of complications and recurrences is always difficult and needs a multidisciplinary approach to define the best option adapted to the patient's condition. With multiple cysts and multiple initial locations, recurrence in multiple organs and especially in the peritoneum represents a good indication of chemotherapy alone,28 which may also be the first step before a hazardous operation in complicated cases. Albendazole is usually preferred at an average daily dosage of 15 mg/kg/day; it must be given continuously, without those treatment interruptions which were recommended in the past. Blood count and transaminases must be checked every week for the first month and every month thereafter.7,8,28 Combination of chemotherapy and surgery or PAIR is increasingly being used. Presurgery treatment with albendazole may facilitate a complete removal of the germinal layer, as shown in this issue by Genetzakis et al.3 A recent report of 52 CE cases treated with surgery and pre- and postsurgery albendazole showed the efficacy of chemotherapy to prevent recurrence, assessed within a 5 to 92 month follow-up.29 Praziquantel, which is protoscolicidal but has no efficacy on germinal layer cells, may be added, especially after surgery when the risk of spillage is high.²⁸ However, no controlled long-term studies have ever evaluated chemotherapy efficacy to prevent recurrence after surgery, as well as the optimal schedule before and after surgery or PAIR and the risk/benefit of a combined treatment with praziquantel. Depending on the team, duration of albendazole therapy ranges between one and eight days before and one and three months after PAIR. It is noteworthy that in the four papers published in this issue, the schedule and duration of albendazole treatment were quite variable: only after surgery for an unknown duration,¹ three sequences of 28 days, with treatment interruptions, before PAIR, and apparently no treatment after the puncture despite the failure of fluid aspiration and ethanol reinjection,² 28 days, only before surgery,³ and six months, only after surgery.4 This clearly indicates the absence of consensus and the need for guidelines.

Assessment of treatment efficacy relies mainly on the morphology and size of the cyst(s), appreciated by repeated ultrasound examinations. A major endpoint is the disappearance of the cyst; however, persistence of ultrasound or CT-scan image may well be associated with parasite death and thus response to the treatment. Serology is of little use to assess cyst viability; specific IgG4 could be good indicators of treatment efficacy but are not widely available.¹⁵

The search for new drugs is ongoing. Attempts at increasing serum concentrations of albendazole have given promising results.^{30,31} Amphotericin B was proposed as salvage treatment in alveolar echinococcosis, due to

Echinococcus multilocularis, but does not seem to work in CE.³² The parasitocidal effect of nitazoxanide was recently proven *in vitro* but has never been tested in human CE.³³ New therapeutic approaches such as radiothermal ablation are currently under investigation.³⁴ However, what is most urgently needed in order to make progress in the treatment of this disease, which still occurs frequently worldwilde, is to construct controlled studies aimed at more clearly specifying the respective place of the various treatment options, including a 'watch and wait' attitude for asymptomatic cysts which may be cured spontaneously.^{35,36}

REFERENCES

- Aribas OK, Kanat F, Turk-Aribas E, Erayman I, Yuksek T. Embolisation of hydatid cysts in the pulmonary artery presenting with haemoptysis. Neth J Med 2007;65:109-11.
- 2. Chalupa P, Holub M, Kaspar M. Abdominal pain in a veterinarian with cysts in the liver. Neth J Med 2007;65(3):119-21.
- 3. Genetzakis M, Lagouniadakis EE, Papadima A, et al. Intact germinal layer of liver hydratid cysts removed after administration of albendazole. Neth J Med 2007;65(3):112-6.
- Gulalp B, Koseoglu Z, Toprac N, et al. Ruptured hydatid cyst following minimal trauma and few signs on presentation. Neth J Med 2007;65(3):117-8.
- 5. Wen H, New RR, Craig PS. Diagnosis and treatment of human hydatidosis. Br J Clin Pharmacol 1993;35:565-74.
- Amman RW, Eckert J. Cestodes. *Echinococcus*. In: Parasitic Diseases of the Liver and Intestines. Gastroenterol Clin North Am 1996;25:655-89.
- Pawlowski Z, Eckert J, Vuitton DA, et al. Echinococcosis in humans: clinical aspects, diagnosis and treatment. In: Eckert J, Gemmell MA, Meslin FX, Pawlowski Z (eds). WHO/OIE Manual on echinococcosis in humans and animals: a public health problem of global concern. OIE Press, Paris, 2001, pp 20-71.
- WHO-Informal Working Group on Echinococcosis. Guidelines for treatment of cystic and alveolar echinococcosis in humans. Bull WHO 1996;74:231-42.
- Dziri C, Haouet K, Fingerhut A. Treatment of hydatid cyst of the liver: where is the evidence? World J Surg 2004;28:731-6.
- 10. Smego RA Jr, Sebanego P. Treatment options for hepatic cystic echinococcosis. Int J Inf Dis 2005;9:69-76.
- 11. Sayek I, Tirnaksiz MB, Dogan R. Cystic hydatid disease: current trends in diagnosis and management. Surgery Today 2004;34:987-96.
- 12. Chautems R, Buhler LH, Gold B, et al. Surgical management and longterm outcome of complicated liver hydatid cysts caused by *Echinococcus* granulosus. Surgery 2005;137:312-6.
- Cooney RM, Flanagan KP, Zehyle E. Review of surgical management of cystic hydatid disease in a resource limited setting: Turkana, Kenya. Eur J Gastroenterol Hepatol 2004;16:1233-6.
- 14. Moreno-Gonzalez E, Loinaz Segurola C, Garcia Urena MA, et al. Liver transplantation for *Echinococcus granulosus* hydatid disease. Transplantation 1994;58:797-800.
- Elsebaie SB, El-Sebae MM, Esmat ME, Nasr MM, Kamel MM. Modified endocystectomy versus pericystectomy in echinococcus granulosus liver cysts: a randomized controlled study, and the role of specific anti-hydatid IgG4 in detection of early recurrence. J Egypt Soc Parasitol 2006;36:993-1006.

- Wu XW, Peng XY, Zhang SJ, Niu JH, Sun H, Xi Y. Formation mechanisms of the fibrous capsule around hepatic and splenic hydatid cyst. Zhongguo Ji Sheng Chong Xue Yu Ji Sheng Chong Bing Za Zhi 2004;22:1-4. (in Chinese)
- Besim H, Karayalcin K, Hamamci O, Gungor C, Korkmaz A. Scolicidal agents in hydatid cyst surgery. HPB Surg 1998;10:347-51.
- Ben Amor N, Gargouri M, Gharbi HA, Golvan YJ, Ayachi K, Kchouck H. [Trial therapy of inoperable abdominal hydatid cysts by puncture] Ann Parasitol Hum Comp 1986;61:689-92. (in French)
- 19. WHO-Informal Working Group on Echinococcosis. PAIR : a new option for the treatment of cystic echinococcosis. WHO, Geneva, 2003.
- Akhan O, Ozmen MN, Dinçer A, Sayek I, and Goçmen A. Liver hydatid disease: long term results of percutaneous treatment. Radiology 1996;198:259-64.
- 21. Felice C, Pirola F, Brunetti E, Dughetti S, Strosselli M, Foglieni CS. A new therapeutic approach for hydatid liver cysts. Gastroenterology 1990;98:1366-8.
- Smego RA Jr, Bhatti S, Khaliq AA, Beg MA. Percutaneous aspirationinjection-reaspiration drainage plus albendazole or mebendazole for hepatic cystic echinococcosis: a meta-analysis. Clin Inf Dis 2003;37:1073-83.
- 23. WHO Informal Working Group on Echinococcosis. International classification of ultrasound images in cystic echinococcosis for application in clinical and field epidemiological settings. Acta Tropica 2003;85:253-61.
- 24. Wang XZ, Yongshou L , Sheng F, Sheng Y. Clinical treatment of hepatic and abdominal hydatidosis with percutaneous puncture drainage and curettage. (Report of 869 cases). Chin J Parasitol Parasitic Dis1994;12:285-7.
- 25. Schipper HG, Laméris JS, van Delden OM, Rauws EA, Kager PA. Percutaneous evacuation (PEVAC) of multivesicular echinococcal cysts with or without cystobiliary fistulas which contain non-drainable material: first results of a modified PAIR method. Gut 2002;50:718-23.
- Avtan L. A new "Perforator Grinder-Aspirator Apparatus (PGAA)" for the minimal access surgery of cystic liver hydatidosis. Hepatogastroenterology 2005;52:339-42.
- 27. Baskaran V, Patnaik PK. Feasibility and safety of laparoscopic management of hydatid disease of the liver. JSLS 2004;8:359-63.
- 28. Kern P. Echinococcus granulosus infection : clinical presentation, medical treatment and outcome. Langenbecks Arch Surg 2003;388:413-20.
- 29. Polat C, Dervisoglu A, Hokelek M, et al. Dual treatment of albendazole in hepatic hydatidosis: new therapeutic modality in 52 cases. J Gastroenterol Hepatol 2005;20:421-5.
- 30. Wen H, New RR, Muhmut M, et al. Pharmacology and efficacy of liposome-entrapped albendazole in experimental secondary alveolar echinococcosis and effect of co-administration with cimetidine. Parasitology 1996;113:111-21.
- Chai J, Menghebat, Wei J, et al. Observations on clinical efficacy of albendazole emulsion in 264 cases of hepatic cystic echinococcosis. Parasitol Int 2004;53:3-10.
- Ali R, Ozkalemkas F, Ozkocaman V, et al. Hydatid disease in acute leukemia: effect of anticancer treatment on echinococcosis. Microbes Infect 2005;7:1073-6.
- Walker M, Rossignol JF, Torgerson P, Hemphill A. In vitro effects of nitazoxanide on *Echinococcus granulosus* protoscoleces and metacestodes. J Antimicrob Chemother 2004;54:609-16.
- Brunetti E, Filice C. Radiofrequency thermal ablation of echinococcal liver cysts. Lancet 2001;358:1464.
- Buttenschoen K, Carli-Buttenschoen D. Echinococcus granulosus infection: the challenge of surgical treatment. Langenbecks Arch Surg 2003;388:218-30.
- 36. Kern P. Medical treatment of echinococcosis under the guidance of Good Clinical Practice (GCP/ICH). Parasitol Int 2006;55 Suppl:S273-82.

Vuitton, et al. Treatment of cystic echinococcosis.

Recurrent erysipelas despite antibiotic prophylaxis: an analysis from case studies

J.B. Koster, B.J. Kullberg, J.W.M. van der Meer*

Department of General Internal Medicine, Radboud University Nijmegen Medical Centre, and Nijmegen University Centre for Infectious Diseases, PO Box 9101, 6500 HB Nijmegen, the Netherlands, *corresponding author: tel.: +31 (0)24-361 88 19, e-mail: j.vandermeer@aig.umcn.nl

ABSTRACT

Background: Erysipelas is a distinctive type of superficial cellulitis of the skin with prominent lymphatic involvement, generally caused by group A streptococci. A substantial proportion of patients experience recurrences of erysipelas, and this may be a reason to install prophylactic antibiotic treatment. Despite such prophylaxis, further recurrences are occasionally encountered.

Objectives: To investigate recurrences of erysipelas during prophylactic antibiotic treatment and to delineate the reasons for such failure.

Methods: Retrospective chart review of 117 adult patients with episodes of erysipelas known in our institution between 1990 and 2004.

Results: Recurrent episodes of erysipelas, despite prophylactic treatment, were found in eight patients. Our analysis indicated noncompliance, incorrect selection and insufficient dosing of antibiotics, and causative pathogens other than streptococci as demonstrable causes of the recurrence of erysipelas. In three patients, a reason for failure could not be identified.

Conclusions: In a minority of cases, erysipelas recurs despite antibiotic prophylaxis. Based on these cases, we first recommend that all efforts are made to (re)confirm the diagnosis of erysipelas and search for the causative microorganism. Based on this information, the right antibiotic with adequate dosing and timing can be selected. The issue of compliance with the prophylactic treatment should be addressed and finally, the clinician should be aware that prophylaxis does not prevent erysipelas in all cases.

INTRODUCTION

Erysipelas is an acute inflammation of the skin, with marked involvement of cutaneous lymphatic vessels. It is a clinically recognisable entity, with sudden onset of fever and a painful erythematous swollen lesion, sharply demarcated from the normal skin. Erysipelas is most commonly caused by β -haemolytic streptococci of group A, less so by group B, C, or G streptococci, and occasionally by *Staphylococcus aureus*.^{1,2} In many patients, factors are present that facilitate the development of erysipelas. The major risk factors in erysipelas are disruption of the skin and lymphoedema.³ Erysipelas can be treated successfully with narrow-spectrum penicillins, such as benzylpenicillin and feneticillin. Patients who are allergic to penicillin may be treated effectively with macrolides.

The recurrence rate of erysipelas is high: nearly 30% has been noted within a two to four year period.⁴ Unfortunately, once erysipelas occurs, damage to the cutaneous lymph vessels often leads to susceptibility for further relapses. To prevent a vicious circle of recurrent erysipelas and vulnerability to subsequent episodes, long-term antibiotic prophylaxis is advocated. Studies have suggested an effect of such prophylaxis, using various antibiotic regimens.⁴⁻⁷ A neglected aspect in studies on prophylaxis for erysipelas is that a few patients still have attacks of erysipelas during antibiotic prophylaxis.^{7.8} In line with this notion, we have encountered patients with recurrent erysipelas despite antibiotic prophylaxis. In this paper, we review these cases and examine the reasons for failure of prophylaxis.

PATIENTS AND METHODS

K E Y W O R D S

Antibiotic prophylaxis, erysipelas, prevention, recurrent erysipelas

Patients with one or more episodes of erysipelas during antibiotic prophylaxis were identified and retrospectively analysed to examine the incidence of recurring erysipelas

despite prophylactic antibiotic treatment and the factors associated with this failure. Patients were identified by searching two databases for the clinical diagnosis of erysipelas: the first database contains data on infectious disease consultations performed in our university medical centre between 1990 and 2004; the second contains the diagnoses of patients at the outpatient clinic for internal medicine from 1999 until 2003. In addition, infectious disease specialists were asked whether they were aware of additional patients.

From the charts of patients with attacks of erysipelas during antibiotic prophylaxis, the following data were collected: I) personal characteristics: gender, age, weight; 2) underlying diseases and/or factors predisposing for erysipelas; 3) attacks of erysipelas before prophylactic treatment; 4) results of diagnostic tests, such as cultures, antistreptolysin titres and anti-DNAse B; 5) treatment of the episodes of erysipelas; 6) prophylactic regimens; 7) the effect of the antibiotic prophylaxis.

RESULTS

In this study, 117 patients with erysipelas were identified. Five patients had an attack despite antibiotic prophylaxis. Three more patients were retrieved from infectious diseases specialists. The characteristics of these eight patients, the sites of erysipelas, and underlying conditions are provided in *table 1*.

The phenomenon of recurrent erysipelas under antibiotic prophylaxis will further be described on the basis of three illustrative cases.

Patient C

This 29-year-old male had suffered from several episodes of erysipelas affecting the right leg since the age of 17. At 15 years, he underwent an epiphysiodesis of the femur and tibia of his right leg to correct a difference in length. He had been treated with benzathine penicillin 1.2 MU intramuscularly every four weeks as prophylaxis. Despite this treatment, frequent attacks of erysipelas recurred. It turned out that relapses occurred shortly before the next injection was planned.

At the age of 20, the patient was hospitalised for another episode of erysipelas, which was treated with penicillin G. On this occasion, interdigital mycosis was found as a potential portal of entry. In an attempt to reduce the risk of another attack, antimycotic treatment and elastic stockings were prescribed, but despite this, episodes of erysipelas still recurred. The attacks responded well to therapy with roxitromycin.

The patient was first seen at our department at the age of 22. He was put on a prophylactic regimen of benzathine penicillin 1.2 MU every two weeks and this preventive treatment was successfully continued for two years. Six months after stopping, a new episode occurred, and the two-weekly preventive regimen was reinstituted. Despite the prophylaxis, a new attack occurred three months later. This episode probably occurred because the penicillin injection was delayed until 3.5 weeks after the previous dose.

The next episode of erysipelas developed 16 days after the injection of benzathine penicillin. After treatment, a prophylactic regimen of injections strictly administered every two weeks was installed. This prevented recurrences for 2.5 years. On the patient's request, the frequency of administration was again reduced to every three weeks and this led to new episodes of erysipelas. Antibiotic prophylaxis every two weeks has prevented further attacks of erysipelas, for one year of follow-up.

Patient E

This 24-year-old female experienced a minor trauma of her chin at the age of five. The first episode of erysipelas at the age of 14 affected her chin and lower lip. During the following years she had several attacks of erysipelas. After her second hospitalisation at the age of 18, she received

Table	I. Patier	nts ch	aracteris	tics				
Patient	Age (years)	Sex	Weight (kg)	Location	Underlying condition	Site of entry	Age at first episode (years)	Age at start of prophylaxis (years)
А	45	m	113	Right and left leg	Trauma: spinal cord lesion, multiple fractures left leg	Intertrigo	33	39
В	56	m	-	Left leg	Spinal muscular atrophy, fracture left femur		47	52
С	29	m	108	Right leg	Epiphysiodesis right leg	Dermatomycosis	17	19
D	53	f	86	Left arm	Post-breast cancer surgery	Eczema	44	47
Е	24	f	72	Face	Trauma chin		14	18
F	38	m	74	Right and left leg	Short-bowel syndrome, arterial insufficiency right leg	Intertrigo	34	35
G	55	f	62	Right arm	Post-breast cancer surgery	Skin lesion	45	53
Н	39	f	63	Face, neck	Recurrent herpes simplex	Herpetic lesions	29	30

prophylactic treatment, consisting of benzathine penicillin 1.2 MU intramuscularly every four weeks.

She remained free from episodes of erysipelas for 11 months until a new attack at the same site occurred during antibiotic prophylaxis. During this episode, the serology was suggestive for a streptococcal origin: aspartate aminotransaminase (AST) (332 U ml⁻¹) and anti-DNAse (B 879 U ml⁻¹) were both elevated, whereas the antistaphylolysin titre was 0.71 U ml⁻¹. She was referred to our clinic.

The prophylactic regimen was changed to clindamycin 300 mg three times a day. Five months after starting with this regimen, another episode of erysipelas occurred. As the patient was not critically ill, we felt confident to try and see whether it was a dose or a resorption problem. So we switched to intravenous clindamycin 3 x 600 mg. The response to therapy with intravenous clindamycin was rapid. Hereafter, the dose of prophylactic treatment was raised to 300 mg four times a day. Measurement of serum clindamycin showed concentrations of 1.69 and 4.12 mg l⁻¹, which are considered appropriate. Even with the higher oral dose of clindamycin, another episode of erysipelas occurred three months later. Prophylaxis was stopped, and nine months later, she again developed erysipelas.

Patient G

This 55-year-old female was healthy until the age of 44, when breast cancer was diagnosed. A modified radical mastectomy with axillary lymph node dissection was performed. A year later, a tumour was found in her other breast, and a mastectomy with axillary lymph node dissection was performed followed by radiotherapy. Tamoxifen was continued for 2.5 years.

Since the second mastectomy, she experienced several episodes of erysipelas. These episodes would usually follow a small skin defect on the right hand and were characterised by a fiery red, sharply demarcated lesion on one side of the thorax and the right arm, high fever, and systemic toxicity. Response to treatment with either amoxicillin or flucloxacillin was rapid.

Five years after surgery, a reconstruction by a latissimus dorsi muscle flap combined with breast implants was performed, complicated by oedema of the right arm. The episodes of erysipelas increased in frequency. After multiple attacks, the patient was put on benzathine penicillin 1.2 MU intramuscularly every four weeks. The attacks decreased but were not completely prevented. Even injections given every two weeks did not prevent the episodes of erysipelas. There was no clear correlation between the time of injection and the occurrence of erysipelas.

After stopping the prophylactic treatment, the frequency of erysipelas increased to once every one or two months. She was put on a prophylactic regimen of clindamycin 600 mg twice daily, and several months later the dose was decreased to 600 mg once daily. This treatment prevented further episodes of erysipelas for three months, but thereafter breakthroughs occurred.

An overview of the cases of recurrent erysipelas during antibiotic prophylaxis is provided in *table 2*. In most cases, it is not possible to judge whether these recurrent episodes represent relapses from foci within the body or exogenous reinfections.

In a number of cases, a plausible explanation for the failure of prophylaxis and subsequent recurrences could be given on the basis of chart review. These were: 1) noncompliance; 2) incorrect antibiotic; 3) other causative micro-organism; and 4) insufficient antibiotic concentration.

Noncompliance

Two patients experienced an episode of erysipelas when they extended the interval time of the prophylactic regimes. Patient C exceeded the prophylactic schedule by 1.5 weeks, when erysipelas recurred. Patient A had a new attack of erysipelas ten weeks after the last injection.

Incorrect antibiotic

Instead of benzathine penicillin, patient B received a combination of benzathine and procaine-benzylpenicillin. This agent only contains 0.6 MU of benzathine penicillin. Penicillin concentrations in serum are therefore only detectable for about one week.

Other causative micro-organism

Although no culture samples could be obtained, it is likely that the recurrences in patients D and B during antibiotic prophylaxis were not caused by group A streptococci, but by *Staphylococcus aureus*. Patient D developed a skin infection of the left arm four days after the injection of benzathine penicillin. The infection responded to flucloxacillin. Patient B developed an attack of erysipelas one week after the injection of benzathine penicillin 1.2 MU. The initial treatment consisted of feneticillin 1000 mg four times a day. Despite an initial improvement, treatment was unsuccessful. After two weeks, the treatment was changed to clindamycin 600 mg three times a day, which led to an improvement.

Insufficient antibiotic concentration

In three patients, the serum concentrations of the antibiotic agent were probably insufficient. Patient B received clarithromycin 250 mg daily to prevent further episodes of erysipelas. This did not prevent the episode 1.5 weeks later. The recommended therapeutic dose for an adult should be at least 250 mg twice daily. Patients C and H experienced several episodes during prophylaxis with benzathine penicillin 1.2 MU. The occurrence of episodes of erysipelas occurred just before the dose was to

							Reasons for failure of prophylaxis				
Patient	Re- currence	Antibiotic	Dosage	Tim recur		Treatment of erysipelas	Non- compliance	Incorrect antibiotic	Other causative micro- organism	Insufficient antibiotic concen- tration	No explana- tion
А	Ι	benzathine penicillin	1.2 MU/ 4 wk	15	mo	penicillin, feneticillin	v				
В	Ι	procaine penicillin	1.2 MU/ 4 wk					V			
	2	clarithromycin	250 mg/day	1.5	wk					v	
	3	benzathine penicillin	1.2 MU/ 3 wk	Ι	wk	feneticillin failed			v		
С	Ι	benzathine penicillin	1.2 MU/ 4 wk	*						v	
	2	benzathine penicillin	1.2 MU/ 2 wk	3.5	wk		v			v	
	3	benzathine penicillin	1.2 MU/ 2 wk	2	wk	feneticillin					v
	4	benzathine penicillin	1.2 MU/ 3 wk			penicillin, feneticillin					v
D	Ι	benzathine penicillin	1.2 MU/ 4 wk	2	wk	flucloxacillin			v		
	2	benzathine penicillin	1.2 MU/ 3 wk	1.5	wk	amoxicillin					v
Е	Ι	benzathine penicillin	1.2 MU/ 4 wk	9	mo	amoxicillin					v
	2	clindamycin	300 mg t.i.d.			clindamycin <i>iv</i>					v
	3	clindamycin	300 mg q.i.d.			clindamycin <i>iv</i>					v
F	Ι	benzathine penicillin	1.2 MU/ 4 wk								v
G	Ι	benzathine penicillin	1.2 MU/ 4 wk								v
	2	benzathine penicillin	1.2 MU/ 2 wk								v
Н	Ι	benzathine penicillin	1.2 MU/ 4 wk	9	mo	penicillin **				v	

be administered, which may indicate insufficient levels of the antibiotic during the last phase of the administration interval. Indeed, in patient B injections every two weeks and in patient H every three weeks prevented relapses.

No explanation

Recurrences of erysipelas during antibiotic prophylaxis in patients E, F, and G could not be explained. Furthermore, no explanation was available for one episode of erysipelas in patients C and D.

DISCUSSION

Our review of the literature and analyses of case reports clearly indicate that despite antibiotic prophylaxis, erysipelas still recurs.^{7,8} Recurrent erysipelas despite

prophylaxis has gone unnoticed, because cases are rare. A survey in our tertiary care centre among 117 cases of erysipelas yielded eight such cases. It is not usually possible to judge whether these recurrent episodes represent relapses from foci within the body (e.g., within the lymphatic system) or exogenous reinfections.

The analysis of the reasons for failure of preventive therapy in our sample indicates that the recurrence of erysipelas had multiple causes: 1) noncompliance; 2) incorrect antibiotic; 3) other causative micro-organism; 4) insufficient antibiotic concentrations. Importantly, in half of the cases, no valid explanation could be obtained. Thus, the reasons for failure of prophylaxis in these cases remain unclear. We tend to conclude that in such cases, erysipelas may recur despite concentrations of antibiotics that are otherwise considered adequate. We have not been able to find many similar cases in the literature. An important question is whether evidence exists that antibiotic prophylaxis is effective in preventing recurrences of erysipelas. In the older literature, case reports suggested that prolonged antibiotic prophylaxis successfully reduces the frequency of attacks in all patients with recurrent erysipelas.^{8,9} In addition, several clinical studies have addressed this problem. In the study by Duvanel *et al.*⁵ benzathine penicillin 2.4 MU every three weeks was given intramuscularly to 12 patients for six months, after the first attack of erysipelas. There where no recurrences during the period of prophylaxis, but after discontinuation of prophylaxis, three patients experienced a recurrence.

Jorup-Rönström *et al.*⁴ included 143 patients with erysipelas; 29% had recurrences during a follow-up period of two to four years. Only nine patients received antibiotic prophylaxis, which prevented further episodes of erysipelas. After the second recurrence, the calculated cost of prophylaxis with phenoxymethylpenicillin or erythromycin was only marginally lower then the cost of therapy for erysipelas attacks.

Kremer *et al.*⁶ studied erythromycin as a preventive antibiotic in 32 patients who had suffered two or more episodes of erysipelas or cellulitis during a follow-up period of 18 months. Only 11 of 36 patients were included because of recurrent erysipelas. There were no recurrences in the study group, compared with a relapse rate of 50% in the control group.

Sjöblom *et al.*⁷ prescribed antibiotic prophylaxis to 20 patients with a history of two or more attacks of erysipelas. Phenoxymethylpenicillin was given in most cases. A few patients received erythromycin because of a known allergy to penicillin. Despite the antibiotic prophylaxis, two patients had a recurrence, compared with eight patients in the control group. The median follow-up period was 15 months.

Our study has a number of implications for clinicians dealing with recurrent erysipelas (summarised in *table 3*). First, we would recommend that the diagnosis is as certain as it can possibly be. Cultures and serology may be of help to ascertain the cause. Not only should the question be raised whether it is a streptococcal or a staphylococcal infection, but also more rare causes, such as *Campylobacter jejuni*, especially in patients with compromised host defences (e.g., hypogammaglobulinaemia) and *Campylobacter fetus* in patients with other underlying

Table 3. Recurrent erysipelas despite antibioticprophylaxis

- 1. Check compliance
- 2. Reconsider diagnosis (Staphylococcus aureus, Campylobacter species)
- Consider shortening the dosing interval (benzathine penicillin) or raising the dose of oral prophylaxis
- 4. Change regimen, e.g., to clindamycin

illnesses,¹⁰⁻¹² should be considered. Secondly, the clinician should make sure that the correct antibiotic is selected, based on the most likely causative micro-organism. Thirdly, dosing and timing of antibiotic prophylaxis is of great relevance. A problem is that the penicillin concentrations needed for adequate prophylaxis are not known. From a theoretical point of view, it could be argued that the protective serum penicillin concentrations need to be maintained at levels equal or above the minimal inhibitory concentration (MIC) of the causative micro-organism. It is noteworthy that the majority of the patients in this study received benzathine penicillin 1.2 MU every four weeks as the first prophylactic regimen. With this schedule extremely low penicillin concentrations may be present at the end of the dosing interval.¹³ From the literature and also the cases presented here, it is suggested that three-weekly schedules are more effective for preventing erysipelas. In some cases, even two-weekly schedules may be necessary. Another approach to provide protective plasma penicillin levels is increasing the dosage.¹⁴ Doubling the dose prolongs the protective plasma penicillin levels by only one half-life, which in this case may be around seven days.

In addition, the deposition of benzathine penicillin after an injection in the buttocks has been questioned: the majority of injections have been reported to be intralipomatous rather than intramuscular.¹⁵ Finally, the clinician should address the issue of compliance with the prophylactic treatment. If oral prophylaxis is being prescribed, patient information is a crucial issue. The importance of prophylactic treatment to prevent further damage of the lymph vessels and serious infections should be stressed. Importantly, in half of the cases no valid explanation could be obtained. Thus, the reasons for failure of prophylaxis in the cases remain unclear. The insight that prophylaxis does not allow the prevention of all episodes of erysipelas may lead to more systematic investigations of this topic.

REFERENCES

- Mandell GL, Douglas RG, Bennett JE, Dolin R. Principles and practice of infectious diseases. 5th ed. Philadelphia: Churchill Livingstone. 2000.
- Bisno AL, Stevens DL. Streptococcal infections of skin and soft tissues. N Engl J Med 1996;334:240-5.
- Dupuy A, Benchikhi H, Roujeau JC, et al. Risk factors for erysipelas of the leg (cellulits): case-control study. BMJ 1999;318:1591-4.
- Jorup-Rönström C, Britton S. Recurrent erysipelas: predisposing factors and costs of prophylaxis. Infection 1987;15:105-6.
- 5. Duvanel T, Mérot Y, Harms M, et al. Prophylactic antibiotics in erysipelas. Lancet 1985; 1:1401.
- 6. Kremer M, Zuckerman R, Avraham Z, et al. Long-term antimicrobial therapy in the prevention of recurrent soft-tissue infections. J Infection 1991;22:37-40.
- Sjöblom AC, Eriksson B, Jorup-Rönström C, et al. Antibiotic prophylaxis in recurrent erysipelas. Infection 1993;21:390-3.

Koster, et al. Recurrent erysipelas despite antibiotic prophylaxis.

- 8. Bitnun S. Prophylactic antibiotics in recurrent erysipelas. Lancet 1985;1:345.
- 9. Thind P. Prophylactic antibiotics in recurrent erysipelas. Lancet 1985;1:986.
- Kerstens PJ, Endtz HP, Meis JF, et al. Erysipelas-like skin lesions associated with *Campylobacter jejuni* septicemia in patients with hypogammaglobulinemia. Eur J Clin Microbiol Infect Dis 1992;11:842-7.
- Cone LA, Dreisbach PB, Hirschberg J, Secar C, Dreisbach LP, Salatich W. Cellulitis and Septic Arthritis Caused by *Campylobacter fetus* and *Campylobacter jejuni*: Report of 2 Cases and Review of the Literature. J Clin Rheumatol 2003;9:362-9.
- 12. Monselise A, Blickstein D, Ostfeld I, Segal R, Weinberger M. A case of cellulitis complication *Campylobacter jejuni* subspecies jejuni bacteremia and review of the literature. Eur J Clin Microbiol Infect Dis 2004;23:718-21.
- Kaplan EL, Berrios X, Speth J, et al. Pharmacokinetics of benzathine penicillin G: Serum levels during the 28 days after intramuscular injection of 1,200,000 units. J Pediatr 1989;115:146-50.
- 12. Currie BJ, Burt T, Kaplan EL. Penicillin concentrations after increased doses of benzathine penicillin G for prevention of secondary rheumatic fever. Antimicrob Agents Chemother 1994;38:1203-4.
- Cockshott WP, Thompson GT, Howlett LJ, Seeley ET. Intramuscular or intralipomatous injections? N Engl J Med 1982;307:356-8.

Koster, et al. Recurrent erysipelas despite antibiotic prophylaxis.

Glucose dysregulation in nondiabetic patients with ST-elevation myocardial infarction: acute and chronic glucose dysregulation in STEMI

S. Rasoul¹, J.P. Ottervanger^{1*}, H.J.G. Bilo², J.R. Timmer¹, A.W.J. van 't Hof¹, J.H.E. Dambrink¹, L.D. Dikkeschei³, J.C.A. Hoorntje¹, M.J. de Boer¹, F. Zijlstra⁴

Departments of 'Cardiology, ²Internal Medicine and ³Laboratory Medicine, Isala Clinics, PO Box, 10500, 8000 GM Zwolle, the Netherlands, ⁴University Medical Centre, Groningen, the Netherlands, ^{*}corresponding author: tel.: +31 (0)38-424 23 74, fax.: +31 (0)38-424 37 33, e-mail: v.r.c.derks@isala.nl

ABSTRACT

Background: Admission hyperglycaemia is associated with an increased risk of mortality after myocardial infarction. Whether long-term glucose dysregulation (assessed by HbAIc) is more important than acute hyperglycaemia is unknown. We evaluated the prognostic value of admission glucose and HbAIc levels in nondiabetic patients with STsegment elevation acute myocardial infarction (STEMI).

Methods: In 504 unselected, consecutive patients with STEMI, glucose and HbA1c levels were measured on admission. Glucose was categorised as <11.1 mmol/l (n=422) and \geq 11.1 mmol/l (n=82). HbA1c levels were categorised as <6.0% (n=416) and \geq 6.0% (n=88). Mean follow-up was 1.6±0.6 years.

Results: Patients with hyperglycaemia on admission were comparable with those with normoglycaemia. However, patients with HbA1c \geq 6.0%, as compared with those with HbA1c <6%, were older, were more often on β -blockers and more frequently had multivessel disease. Thirty-day mortality in the subsequent glucose categories (<11.1 mmol/l and \geq 11.1 mmol/l) was 4% and 19% (p<0.001) and in the subsequent HbA1c categories (<6% and \geq 6%) was 5% and 12% (p=0.03). After multivariable analyses, admission glucose (OR 4.91, 95% CI 2.03 to 11.9, p< 0.001) but not HbA1c (OR 1.33, 95% CI 0.48 to 3.71, p=0.58) was significantly associated with 30day mortality. Among 30-day survivors, neither admission glucose nor HbA1c were predictors of long-term mortality.

Conclusion: Elevated admission glucose is an important predictor of 30-day outcome after STEMI, while prior longterm glucose dysregulation is a covariate of other high-risk clinical characteristics. Among 30-day survivors, neither admission blood glucose nor HbAIC were predictors of long-term outcome.

KEYWORDS

ST-elevation acute myocardial infarction, admission glucose, HbA1c, outcome

INTRODUCTION

In patients with acute coronary syndrome (ACS), up to 40% have impaired blood glucose levels on admission.¹ This has been associated with increased mortality, irrespective of diabetic status.²⁻⁷ Recent evidence has shown that chronic glucose dysregulation, assessed by HbA1c levels, is also of prognostic value with regard to future cardiovascular disease and congestive heart failure.⁸ A previous study with a small sample size (n=146) suggested, however, that admission blood glucose but not HbA1c predicts short-term mortality after ACS.⁹ It is unclear whether glucose dysregulation is associated with poor long-term prognosis among 30-day survivors.

We aimed to investigate the 30-day and long-term prognostic value of both admission glucose and HbA1c levels in patients with STEMI.

MATERIALS AND METHODS

Patients

It concerns a single-centre, prospective, follow-up study of unselected patients. During a period of 22 months, from April 2002 till February 2004, admission glucose and HbA1c were measured in 504 STEMI patients, none with previously documented diabetes mellitus. If patients revisited our hospital with one or more reinfarction during

the study period, only the first visit was recorded. Data from the patient's medical records were collected in a dedicated database.

Laboratory measurements

HbAic was measured using a high-performance liquid affinity chromatography (HPLC) (Primus GLC 385). This method has an interassay coefficient of variation of 0.51%. Glucose was measured by a hexokinase method using a Modular PPE module device (Roche analytics).

Definitions of clinical diagnosis

STEMI was defined as the presence of chest pain, an electrocardiogram with ST-segment elevation of more than I mm (0.I mV) in two or more contiguous leads and a subsequent rise of CK-MB of more than 6% of the total CK, whenever CK was >200 U/l (men) or >170 U/l (women). Previous CAD was defined as a history of myocardial infarction, coronary artery bypass grafting (CABG) or percutaneous coronary intervention (PCI). Diabetes was defined as the use of insulin or glucose-lowering medication on admission or a diet for diabetes documented in the medical history. Hyperglycaemia was defined as glucose ≥11.1 mmol/l based on nonfasting cut-off values for hyperglycaemia from the guidelines of the American Diabetic Association.¹⁰ An HbA1c ≥6.0% was considered an elevated HbAIC.^{II} Follow-up information with regard to mortality status was obtained in August 2005. All outpatients' reports were reviewed and general practitioners were contacted by phone. In order to distinguish the short-term and long-term effects, admission glucose and HbAIc, long-term outcome was only assessed among 30-day survivors.

Statistical analysis

Statistical analysis was performed using SPSS 12.0. Differences between group means were tested by twotailed Student's t-test. A χ^2 statistic was calculated to test differences between proportions, with calculation of relative risks and exact 95% confidence intervals. Fisher's exact test was used when the expected value of cells was <5. Statistical significance was defined as a p value <0.05. Admission glucose was included as a categorical variable (<11.1 mmol/l and \geq 11.1 mmol/l). HbA1c levels were included as a categorical variable (<6.0% and \geq 6.0%). Cox proportional hazards regression models were used to estimate hazard ratios of clinical variables with regard to mortality.

RESULTS

During the study period, 587 patients with STEMI were admitted to our hospital, 504 (86%) of whom without previously diagnosed diabetes. Mean age was 63 ± 13 years and 72% were male. A total of 474 (94%) underwent immediate

coronary angiography, and percutaneous intervention was performed in 428 (85%) of the patients. There were 82 patients (16%) with hyperglycaemia and 88 patients (17%) with HbA1c \geq 6.0%. Of the 82 patients with hyperglycaemia, 29 (35%) also had elevated HbA1c, compared with 53 patients (14%) with normoglycaemia (p<0.001). Baseline characteristics of patient groups based on glucose and HbA1c categories are shown in *tables* 1 and 2, respectively.

Patients with hyperglycaemia were comparable with those with admission glucose <11.1 mmol/l, but less often had sinus rhythm and had higher HbA1c levels (*table 1*). Patients with HbA1c \geq 6% were significantly older, had a higher prevalence of previous cerebrovascular disease, were more often on β -blockers and more often had multivessel disease.

Outcome

On discharge eight patients were treated with glucoselowering medication. Follow-up was complete in 496 (98%) patients, with a mean duration of 1.6 \pm 0.6 years.

Thirty-day mortality

At 30 days, 32 patients (7%) had died. The patients who died during follow-up were older, more often had a history of stroke, were less often smokers and less often had a positive family history. Of the patients with a glucose <11.1 mmol/l, 17 patients (4%) died compared with 15 patients (19%) with hyperglycaemia (p<0.001).

Mortality curves of the two patient groups according to admission glucose are shown in *figure 1*. Patients with an HbA1c <6.0% had a mortality of 22 (5%) compared with 10 (12%) in patients with an HbA1c of \geq 6.0 (p=0.03). Mortality curves of the patient groups according to HbA1c level are shown in *figure 2*.

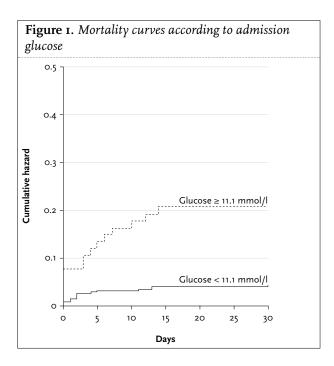

Netherlands The Journal of Medicine

Variable	Ν	Glucose <11.1	Ν	Glucose ≥11.1	P value
Age	422	63 ± 13	82	64 ± 12	0.64
Male	422	308 (73%)	82	54 (66%)	0.19
SBP	360	129 ± 24	63	126 ± 30	0.36
DBP	360	79 ± 16	63	76 ± 20	0.32
History of					
• MI	419	56 (13%)	81	8 (10%)	0.39
• PCI	418	34 (8%)	81	6 (7%)	0.83
• CABG	418	19 (5%)	81	I (I%)	0.22
• CVA	419	11 (3%)	81	I (I%)	0.70
Hypertension	353	99 (28%)	63	25 (40%)	0.06
Hyperlipidaemia	357	82 (23%)	64	16 (25%)	0.72
Family CAD	353	142 (40%)	63	27 (43%)	0.70
Smoke	353	187 (53%)	63	26 (41%)	0.09
Anterior infarct location	412	185 (45%)	80	39 (49%)	0.53
CAG	422	406 (96%)	82	75 (92%)	0.06
• I-VD	396	231 (58%)	72	44 (61%)	0.81
• ≥2-VD	396	165 (42%)	72	28 (39%)	0.81
TIMI flow pre-PCI 0	380	225 (59%)	69	37 (54%)	0.15
TIMI flow post-PCI 3	371	342 (92%)	67	59 (88%)	0.26
Glucose	422	7.9 ± 1.4	82	14 ± 3.0	<0.001
HbA1c	422	5.6 ± 0.4	82	6.1 ± 1.1	<0.001
Mortality					
• 30-day	415	17(4%)	81	15(19%)	<0.001
Long-term	398	17 (4%)	66	3 (5%)	0.92

SBP = systolic blood pressure; DBP = diastolic blood pressure; MI = myocardial infarction; PCI = percutaneous coronary interventions; CABG = coronary artery bypass grafting; CVA = cerebrovascular accident; CAD = coronary artery disease; CAG = coronary angiography; VD = vessel disease; TIMI = Thrombolysis In Myocardial Infarction.

Variable	Ν	HbA1c <6%	Ν	HbA1c ≥6	P value
Age	416	62 ± 14	88	68 ± 11	<0.001
Male	416	296 (71%)	88	66 (75%)	0.46
SBP	348	127 ± 24	75	133 ± 28	0.059
DBP	348	78 ± 17	75	80 ± 8	0.35
History of					
• MI	412	51 (12%)	88	13 (15%)	0.54
• PCI	411	31 (8%)	88	9 (10%)	0.40
• CABG	411	18 (4%)	88	2 (2%)	0.55
• CVA	412	7 (2%)	88	5 (6%)	0.027
Hypertension	348	99 (28%)	68	35 (37)	0.17
Hyperlipidaemia	353	80 (23%)	68	18 (27%)	0.50
Family CAD	348	142 (41%)	68	27 (40%)	0.87
Smoking	348	175 (51%)	68	37 (54%)	0.056
Anterior infarct location	408	188 (45%)	84	41 (49%)	0.58
CAG	416	400(96%)	88	81(92%)	0.09
• I-VD	391	241 (62%)	77	34 (44%)	0.028
• ≥ 2-VD	391	150 (38%)	77	43 (56%)	0.028
TIMI flow pre-PCI 0	379	227 (60%)	69	35 (51%)	0.053
TIMI flow post-PCI 3	371	341 (92%)	67	60 (90%)	0.52
Glucose	416	8.6 ± 2.6	88	10.4 ± 3.6	<0.001
HbAic	416	5.5 ± 0.2	88	6.6 ± 0.9	<0.001
Mortality					
• 30-day	408	22 (5%)	86	10 (12%)	0.03
Long-term	388	15 (4%)	76	5 (7%)	0.23

SBP = systolic blood pressure; DBP = diastolic blood pressure; MI = myocardial infarction; PCI = percutaneous coronary interventions; CABG = coronary artery bypass grafting; CVA = cerebrovascular accident; CAD = coronary artery disease; CAG = coronary angiography; VD = vessel disease; TIMI = Thrombolysis In Myocardial Infarction.

Netherlands The Journal of Medicine

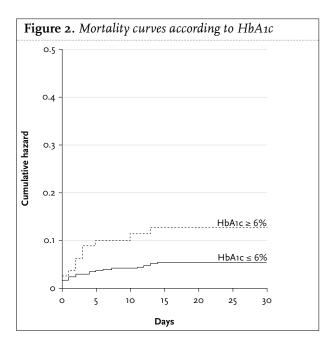

Long-term outcome among 30-day survivors

Long-term mortality in the subsequent glucose categories (<11.1 mmol/l and ≥11.1 mmol) was 4% and 5% (p<0.92). In patients with an HbA1c of <6.0% long-term mortality was 4% compared with 7% in patients with an HbA1c ≥6.0% (p=0.23).

Multivariate analysis

To investigate whether the association between elevated glucose levels, HbA1c levels and 30-day outcome were independent of the differences in the baseline characteristics, multivariate analysis was performed. Included variables were age, gender, multivessel disease and HbA1c. Because there was a significant association between HbA1c and glucose, they were separately included in the multivariate analysis. Independent predictors of 30-day mortality were increased age (HR 1.04 per year, 95% CI 1.01 to 1.07, p=0.013) and elevated admission glucose (OR 4.91, 95% CI 2.03 to 11.9, p<0.001). An elevated HbA1c level was not significantly associated with a higher mortality (OR 1.33, 95% CI 0.48 to 3.71, p=0.58).

DISCUSSION

This study evaluated the prognostic value of admission glucose and HbAIC in patients with STEMI. Elevated glucose levels on admission were a strong and independent predictor of 30-day mortality. Elevated HbAIC was also associated with a worse prognosis but this was not an independent predictor of mortality. Neither admission glucose nor HbAIC were predictors of long-term mortality.

Prognostic value of HbA1c

HbAIC is an easy marker of long-term glucose regulation, also unmasking minor glycometabolic disease, such as impaired glucose tolerance, impaired fasting glucose or metabolic syndrome.¹²⁻¹⁴ Previous studies have shown that an elevated HbAIC is associated with increased cardiovascular risk in patients with and without diabetes.^{15,16} However, other studies reported conflicting results with regard to chronic glycometabolic states and outcome in patients with acute myocardial infarction.^{5,9,17-19} Malmberg *et al.*⁵ found an association between elevated HbAIC and mortality after myocardial infarction, relative risk (95% CI) 1.07 (1.01-1.21); however, Timmer *et al.* and Cao *et al.* did not confirm this, [1.63 (0.99-2.79] and 1.08 (0.31-3.23)], respectively.^{18,19}

In our study, patients with an elevated HbA1c were older, more often had a history of CVA, were more often on a β -blocker on admission and more often had multivessel disease. However, HbA1c \geq 6.0% was not a predictor of mortality. This is consistent with a previous small sample size study.⁹

Prognostic value of admission glucose

A number of reports have shown the association between elevated admission glucose and poor outcome in patients with myocardial infarction or unstable angina.^{2,8} This adverse association may be independent of other clinical prognostic factors, also in the setting of reperfusion therapy and even after correction for HbA1c levels.^{6,9,18,20,21} *Table 3* shows the individual and pooled unadjusted relative risk of hyperglycaemia for mortality in several studies. All these studies show that hyperglycaemia on admission is associated with a worse outcome after myocardial infarction.

Several studies have reported the long-term effects of hyperglycaemia.¹⁸⁻²⁰ However, most effects of hyperglycaemia may occur in the acute phase of myocardial infarction and these studies did not analyse whether the early effects dominate the entire benefit or whether subsequent follow-up also contributes to their demonstrated results. Elevated glucose is not only a symptom of glucose dysregulation, but also of stress and a more high-risk patient population. It has been shown that higher admission glucose is associated with a higher Killip class, a larger infarct size and a lower ventricular function.¹⁸ Thrombotic properties of platelets are increased in a hyperglycaemic environment and this can result in additional cardiovascular complications.²² Furthermore, elevated glucose levels are accompanied by increased levels of free fatty acids (FFA).²³ These FFA may increase infarct size, compromise myocardial performance during acute coronary syndromes and reduce endothelium-derived vasodilatation in myocardial tissue limiting myocardial reperfusion.²⁴⁻²⁶ In addition, hyperglycaemic-induced endothelial dysfunction, hypercoagulability, platelet dysfunction, and vascular

Table 3. Relative risk of in-hospital and long-term mortal	lity after myocardial infarction in patients with admission
hyperglycaemia	

пүрегдіүсиети				
Study	Publication Year	Number of patients	Follow-up	Relative risk (95% confidence interval)
Foo ²	2003	2127	In-hospital	2.63 (1.67-4.13)
O'Sullivan ³	1991	714	In-hospital	3.20 (1.40-6.65)
Sewdarsen ⁴	1989	277	In-hospital	4.94 (2.15 -11.64)
Lynch ⁸	1994	420	In-hospital	4.33 (4.25-8.54)
Bolk ²⁰	2001	336	≥ı year	2.92 (1.89-4.281)
Stranders ²¹	2004	846	≥ı year	1.64 (1.28-2.10)
Timmer ¹⁸	2005	356	≥ı year	1.94 (1.08-3.40)
Pooled relative risk				1.41 (121-1.66)

smooth muscle dysfunction may also contribute to the worse outcome in STEMI patients with hyperglycaemia on admission. $^{\rm 27\cdot31}$

In the current study we found no relation between admission glucose and long-term outcome among 30-day survivors. A possible explanation is that glucose levels drop after the acute phase of myocardial infarction, which is shown to be associated with an improved outcome.³² This drop in glucose levels may at last partially be due to the drop in stress hormones after the acute phase of myocardial infarction.³³ Oswald *et al.* showed that stress hormones are the main determinants of plasma glucose in nondiabetic patients with acute myocardial infarction.³⁴ Others have reported the proportional release of stress hormones to the severity of myocardial infarction.³⁵

In our study, there were no major differences in baseline characteristics according to admission glucose. However, elevated glucose levels on admission, but not chronic glucose dysregulation, were a strong and independent predictor of 30-day term mortality. These findings are similar to those reported in diabetes.¹⁹

CONCLUSION

In patients with STEMI, elevated admission blood glucose is an important independent predictor of 30-day outcome, while elevated HbAIc reflects a more high-risk patient population. Among 30-day survivors neither admission blood glucose nor HbAIc predicts worse outcome.

REFERENCES

- 1. Norhammar A, Tenerz A, Nilsson G, et al. Glucose metabolism in patients with acute myocardial infarction and no previous diagnosis of diabetes mellitus: a prospective study. Lancet 2002;359:2140-4.
- Foo K, Cooper J, Deaner A, et al. A single serum glucose measurement predicts adverse outcomes across the whole range of acute coronary syndromes. Heart 2003;89:512-6.
- O'Sullivan JJ, Conroy RM, Robinson K, Hickey N, Mulcahy R. Inhospital prognosis of patients with fasting hyperglycemia after first myocardial infarction. Diabetes Care 1991;14:758-60.

- Sewdarsen M, Vythilingum S, Jialal I, Becker PJ. Prognostic importance of admission plasma glucose in diabetic and non-diabetic patients with acute myocardial infarction. QJM 1989;71:461-6.
- 5. Malmberg K, Norhammar A, Wedel H, Ryden L. Glycometabolic state at admission: important risk marker of mortality in conventionally treated patients with diabetes mellitus and acute myocardial infarction: longterm results from the Diabetes and Insulin-Glucose Infusion in Acute Myocardial Infarction (DIGAMI) study. Circulation 1999;99:2626-32.
- Wahab NN, Cowden EA, Pearce NJ, Gardner MJ, Merry H, Cox JL. Is blood glucose an independent predictor of mortality in acute myocardial infarction in the thrombolytic era? J Am Coll Cardiol 2002;40:1748-54.
- Capes SE, Hunt D, Malmberg K, Gerstein HC. Stress hyperglycemia and increased risk of death after myocardial infarction in patients with and without diabetes: a systematic overview. Lancet 2000;355:773-8.
- Lynch M, Gammage MD, Lamb P, Nattrass M, Pentecost BL. Acute myocardial infarction in diabetic patients in the thrombolytic era. Diabetes Med 1994;11:162-5.
- Coisne D, Mauco G, et al. Prognostic value of admission plasma glucose and HbA in acute myocardial infarction. Diabet Med 2004;21:305-10.
- 10. Report of the Expert Committee on the Diagnosis and Classification of Diabetes Mellitus. Diabetes Care 2002;25:S1-147.
- 11. American Diabetes Association. Standards of medical care in diabetes. Diabetes Care 2005;suppl 1:S4-36.
- 12. Gerstein HC, Yusuf S. Dysglycaemia and risk of cardiovascular disease. Lancet 1996;347:949-50.
- Malik S, Wong ND, Franklin SS, et al. Impact of the metabolic syndrome on mortality from coronary heart disease, cardiovascular disease, and all causes in United States adults. Circulation 2004;110:1245-50.
- Jesudason DR, Dunstan K, Leong D, Wittert GA. Macrovascular risk and diagnostic criteria for type 2 diabetes: Implications for the use of FPG and HbA(1c) for cost-effective screening. Diabetes Care 2003;26:485-90.
- Selvin E, Marinopoulos S, Berkenblit G, et al. Meta-analysis: glycosylated hemoglobin and cardiovascular disease in diabetes mellitus. Ann Intern Med 2004;141:421-31.
- Khaw KT, Wareham N, Bingham S, Luben R, Welch A, Day N. Association of hemoglobin A1c with cardiovascular disease and mortality in adults: the European prospective investigation into cancer in Norfolk. Ann Intern Med 2004;141:413-20.
- 17. Yudkin JS, Oswald GA. Determinants of hospital admission and case fatality in diabetic patients with myocardial infarction. Diabetes Care 1988;11:351-8.
- Timmer JR, Bilo HJG, Ottervanger JP, Dambrink JHE, Miedema K, Hoorntje JCA, Zijlstra F. Dysglycemia in suspected acute coronary syndromes. Eur J Intern Med 2005;16:29-33.
- Cao JJ, Hudson M, Jankowski M, Whitehouse F, Weaver WD. Relation of chronic and acute glycemic control on mortality in acute myocardial infarction with diabetes mellitus. Am J Cardiol 2005;96:183-6.
- Bolk J, van der Ploeg T, Cornel JH, Arnold AE, Sepers J, Umans VA. Impaired glucose metabolism predicts mortality after a myocardial infarction. Int J Cardiol 2001;79:207-14.

The Journal of Medicine

- 21. Stranders I, Diamant M, van Gelder RE, et al. Admission blood glucose level as risk indicator of death after myocardial infarction in patients with and without diabetes mellitus. Arch Intern Med 2004;164:982-8.
- 22. Gresele P, Guglielmini G, De Angelis M, et al. Acute, short-term hyperglycemia enhances shear stress-induced platelet activation in patients with type II diabetes mellitus. J Am Coll Cardiol 2003;41:1013-20.
- Opie LH. Metabolism of free fatty acids, glucose and catecholamines in acute myocardial infarction. Relation to myocardial ischemia and infarct size. Am J Cardiol 1975;36:938-53.
- 24. Opie LH. Glucose and the metabolism of ischaemic myocardium. Lancet 1995;345:1520-1.
- Neely JR, Grotyohann LW. Role of glycolytic products in damage to ischemic myocardium. Dissociation of adenosine triphosphate levels and recovery of function of reperfused ischemic hearts. Circ Res 1984;55:816-24.
- 26. Lind L, Fugmann A, Branth S, et al. The impairment in endothelial function induced by non-esterified fatty acids can be reversed by insulin. Clin Sci 2000;99:169-74.
- Johnstone MT, Creager SJ, Scales KM, Cusco JA, Lee BK, Creager MA. Impaired endothelium-dependent vasodilation in patients with insulindependent diabetes mellitus. Circulation 1993;88:2510-6.

- Ceriello A, Quatraro A, Marchi E, et al. The role of hyperglycaemia-induced alterations of antithrombin III and factor X activation in the thrombin hyperactivity of diabetes mellitus. Diabet Med 1990;7:343-8.
- 29. Vinik AI, Erbas T, Park TS, Nolan R, Pittenger GL. Platelet dysfunction in type 2 diabetes. Diabetes Care 2001;24:1476-85.
- Beckman JA, Creager MA, Libby P. Diabetes and atherosclerosis epidemiology, pathophysiology, and management. JAMA 2002;287:2570-81.
- Suzuki LA, Poot M, Gerrity RG, Bornfeldt KE. Diabetes accelerates smooth muscle accumulation in lesions of atherosclerosis lack of direct growthpromoting effects of high glucose levels. Diabetes 2001;50:851-60.
- 32. Goyal A, Mahaffey KW, Garg J, et al. Prognostic significance of the change in glucose level in the first 24 h after acute myocardial infarction: results from the CARDINAL study. Eur Heart J 2006;27:1289-97.
- Tenerz A, Nilsson G, Forberg R, et al. Basal glucometabolic status has an impact on long-term prognosis following an acute myocardial infarction in non-diabetic patients. J Intern Med 2003;254:494-503.
- Oswald GA, Smith CC, Betteridge DJ, Yudkin JS. Determinants and importance of stress hyperglycaemia in non-diabetic patients with myocardial infarction. Br Med J (Clin Res Ed) 1986;293:917-22.
- Karlsberg RP, Cryer PE, Roberts R. Serial plasma catecholamine response early in the course of clinical acute myocardial infarction: relationship to infarct extent and mortality. Am Heart J 1981;102:24-9.



Rasoul, et al. Acute and chronic glucose dysregulation in STEMI.

MARCH 2007, VOL. 65, NO. 3

Low-dose fondaparinux in suspected heparininduced thrombocytopenia in the critically ill

J.P.J. Wester^{1*}, A. Leyte², H.M. Oudemans-van Straaten¹, R.J. Bosman¹, J.I. van der Spoel¹, E.A.F. Haak³, L. Porcelijn⁴, D.F. Zandstra¹

Departments of ¹Intensive Care Medicine, ²Haematology and Clinical Chemistry and ³Clinical Pharmacy, Onze Lieve Vrouwe Gasthuis, PO Box 95500, 1090 HM Amsterdam, and ⁴Sanquin, Amsterdam, the Netherlands, ^{*}corresponding author: tel.: +31 (0)20-599 30 07, fax.: +31 (0)20-599 21 28, e-mail: j.p.j.wester@olvg.nl.

ABSTRACT

Background: In critically ill patients, heparin-induced thrombocytopenia (HIT) is estimated to account for approximately I to 10% of all causes of thrombocytopenia. HIT exerts a strong procoagulant state. In case of suspected HIT, it is an important clinical decision to stop heparin and start treatment with alternative nonheparin anticoagulation, awaiting the results of laboratory testing for the final diagnosis of HIT (bridging therapy). Fondaparinux acts by factor Xa inhibition and expresses no cross-reactivity with HIT antibodies. Excretion of fondaparinux is mainly renal. We describe our early experience with fixed low-dose fondaparinux bridging therapy and monitoring of anticoagulant activity for safety reasons.

Methods: This retrospective cohort study was conducted in a closed format general intensive care unit in a teaching hospital. Consecutive critically ill patients suspected of HIT were treated with fondaparinux after discontinuation of unfractionated heparin or nadroparin. Anti-Xa levels were determined afterwards.

Results: Seven patients were treated with fondaparinux 2.5 mg/day for 1.8 to 6.5 days. Anti-Xa levels varied from 0.1 to 0.6 U/ml. A negative correlation was found between creatinine clearance and mean and maximum anti-Xa levels. No thromboembolic complications occurred. Bleeding complications were only minor during fondaparinux treatment. Transfusion requirements did not differ significantly between treatment episodes with fondaparinux or with heparin anticoagulants.

Conclusion: In this small sample of critically ill patients suspected of HIT, bridging therapy with fixed low-dose fondaparinux resulted in prophylactic and therapeutic anti-Xa levels. Monitoring of anticoagulant activity is advised in patients with renal insufficiency.

KEYWORDS

Critically ill, fondaparinux sodium, heparin-induced thrombocytopenia, pentasaccharide

INTRODUCTION

In critically ill patients, a decrease in the platelet count is frequently observed. Heparin-induced thrombocytopenia (HIT) is estimated to account for approximately I to 10% of all causes of thrombocytopenia.¹ When HIT is suspected an important clinical process of diagnostic and therapeutic strategies starts. Diagnostic laboratory testing needs to be performed to support the diagnosis. Due to the strong procoagulant character of HIT, it may be necessary to stop heparin-like drugs promptly and to start treatment with alternative nonheparin anticoagulation.² We call the pre-emptive treatment of suspected HIT, awaiting the test results for the final diagnosis of HIT, bridging therapy. The diagnosis of HIT is based upon the combination of clinical criteria and laboratory test results according to the diagnostic classification systems as developed by the International Society on Thrombosis and Haemostasis (ISTH).^{3,4} Continuation of the alternative nonheparin anticoagulation depends on the final diagnosis of HIT.

For treatment of HIT, danaparoid, lepirudin and argatroban are to date the most widely used nonheparin anticoagulants.⁵⁻⁸ All three drugs have their advantages and disadvantages (*table 1*). In 5 to 10% of cases, Danaparoid, with an anti-Xa:anti-IIa ratio of 28:1, exerts cross-reactivity with antibodies against the heparin/platelet factor 4 (PF4) complex, known as HIT antibodies. Lepirudin can induce antilepirudin antibodies, which may lead to a strong increase of lepirudin activity and anaphylaxis at re-exposure. Excretion of danaparoid and

lepirudin is mainly renal, which may lead to accumulation of anticoagulant activity in case of renal impairment. Argatroban has a short half-life and is metabolised hepatically. In critically ill patients with the multiple organ dysfunction syndrome, the dose has to be adjusted to prevent anticoagulant accumulation due to an apparent degree of hepatic dysfunction.9 Argatroban is not available in the Netherlands.* Neutralising agents are lacking for all three drugs. Each of these drugs can lead to an increased risk of bleeding, especially in critically ill patients who are already prone to bleeding complications due to thrombocytopenia, other coagulopathies, recent surgery and the necessity of frequent invasive procedures. In this complex situation a balance should be found between the prevention of HIT-induced thromboembolic complications and nonheparin anticoagulant-induced bleeding complications.

In search of a more favourable nonheparin anticoagulant for the treatment of HIT, fondaparinux has emerged as a suitable alternative with possibly a more favourable benefit/harm profile (*table 1*). Fondaparinux, a newly developed synthetic pentasaccharide, inhibits thrombin generation by antithrombin-mediated factor Xa inhibition.¹⁰ Some characteristics of fondaparinux are not different to the other alternative anticoagulants. Excretion is also mainly renal in an unmetabolised form and renal failure can lead to accumulation of anticoagulant activity.¹¹ However, other characteristics of fondaparinux seem to be advantageous compared with the other drugs. *In vitro*, fondaparinux exerts very low cross-reactivity with HIT antibodies.¹² *In vivo*, anti-fondaparinux/PF4 antibodies can be generated but clinical HIT does not develop.¹³ In healthy volunteers, recombinant human factor VIIa emerged as a possible antidote for fondaparinux.¹⁴ Fondaparinux is less costly. Finally, documented clinical experience with prophylactic and therapeutic use of fondaparinux for HIT is emerging.¹⁵⁻²⁰

Based upon the possibly favourable characteristics we decided to use fondaparinux for the treatment of critically ill patients with suspected HIT awaiting the definite diagnostic classification. Arbitrarily we chose a fixed prophylactic dose of 2.5 mg/day anticipating a possible accumulation of anticoagulant activity in critically ill patients with a certain degree of kidney dysfunction. The

*All four drugs (danaparoid, fondaparinux, lepirudin and argatroban) are available for treatment of (suspected) HIT in the Netherlands.

Drug	Mechanism of anticoagulation	Monitoring	Pro	Con	Clearance	T ¹ /2	Dose adjustmen
Danaparoid Heparinoid from pig-intestinal mucosa	Anti-Xa/anti-IIa 28 : 1	Anti-Xaª		 5-10% cross-react- ivity to anti-H/PF4 Accumulation in ARF Not an antagonist 	Mainly renal	Normal: 25 h Anuria: increased	In renal failure
Fondaparinux Synthetic pentasaccharide	Anti-Xa antithrombin- mediated	Anti-Xa ^b	 Very low cross- reac- tivity to anti-H/PF4 rFVIIa is potential partial antagonist 	 Accumulation in ARF 	Renal	Normal: 15-20 h Anuria: increased	In renal failure
Lepirudin (Recombinant- hirudin) direct thrombin inhibitor	Anti-IIa direct irreversible	ECT APTT is unreliable ^c	• No cross- reactivity to anti-H/PF4	 Accumulation in ARF Antihirudin anti- bodies increase the anticoagulant effect Increased bleeding Anaphylaxis at re-exposure Not an antagonist 	Renal	Normal: 60-100 min Anuria: 1.5-15h	In renal failure
Argatroban Synthetic direct thrombin inhibitor	Anti-IIa direct reversible	APTT	 No cross- reactivity to anti-H/PF4 	Limited availability outside USANot an antagonist	 Hepatic Faecal excretion (16%) Renal (20%) 	39-51 min	In hepatic failure

Anti-H/PF4 = antiheparin/platelet factor 4 antibodies; ECT = ecarin clotting time; rFVIIa = recombinant factor VIIa. *Anti-Xa is not a reliable predictor of bleeding; ^bUnknown whether anti-Xa is a reliable predictor of bleeding; ^cDose-dependent prolongation of APTT in the low-dose range, at higher doses APTT increase is relatively smaller; a higher degree of anticoagulation is therefore easily missed.

Wester, et al. Low-dose fondaparinux in suspected HIT in the ICU.

anticoagulant activity of fondaparinux was measured by anti-Xa levels. In this article, we describe our early clinical experience with low-dose fondaparinux bridging therapy, with a focus on monitoring of the anticoagulant activity for safety reasons.

MATERIALS AND METHODS

Study design

This assessment was performed as a retrospective cohort study. On 28 November 2002, the Institutional Drug Committee of our hospital approved the use of fondaparinux sodium (Arixtra, the Netherlands; 2.5 mg/0.5 ml) for the treatment of suspected HIT in the critically ill. This indication concerns off-lable use. Fondaparinux is licensed for venous thromboprophylaxis in orthopaedic surgery. To monitor the safety of this novel therapy we determined anticoagulant activities in relationship to calculated endogenous creatinine clearances in the first series of patients for six months. The protocol for the start of fondaparinux treatment was not submitted to the Institutional Medical Ethics Committee. No informed consent was asked of the patients or their legal representatives.

For patients with suspected HIT, a strict diagnostic and therapeutic strategy was followed during the observation period. We used the ISTH classification system to estimate the pretest probability of HIT.4 If the pretest probability was intermediate or high, unfractionated heparin (UFH) or nadroparin was stopped, a blood sample for HIT antibody testing was drawn and, awaiting the test results, fondaparinux 2.5 mg/day was administered as a oncedaily subcutaneous injection at o6.00 hours or as a continuous intravenous infusion without loading dose at the discretion of the treating intensivist. The ISTH diagnostic classification system was used for the final diagnosis of HIT.3 If HIT was classified as unlikely or possible, fondaparinux was stopped and UFH or nadroparin restarted. If HIT was classified as probable or definite, fondaparinux was continued.

Blood samples were drawn for monitoring the anticoagulant activity of fondaparinux by measurement of anti-Xa levels. Anti-Xa levels were measured before the start of anticoagulation with fondaparinux and every treatment day at 08.00 and 18.00 hours. The endogenous creatinine clearance was calculated from the serum creatinine level in the 06.00 hour routine blood sample and a six-hour urine sample collected between 06.00 and 12.00 hours according to the formula: creatinine clearance (ml/min) = [urine creatinine (mmol/l) x urine volume (ml)/serum creatinine (μ mol/l) x urine collection time (min)].

Thromboembolic complications, bleeding complications and the amount of transfusion products administered were documented during the three episodes of anticoagulation, which we distinguished in the natural course of suspicion of HIT: I) UFH or nadroparin before start of fondaparinux; 2) fondaparinux bridging therapy; and 3) UFH or nadroparin after fondaparinux bridging therapy. An intensive care information system (MetaVision, IMD Soft, Tel Aviv, Israel) was used for prospective data collection.

Patients and setting

Consecutive patients with suspicion of HIT were treated with fondaparinux in an 18-bed tertiary referral closed format general ICU in a university-affiliated teaching hospital. A team of intensivists takes responsibility for the intensive treatment including antithrombotic treatment, a restrictive transfusion strategy and high volume continuous venovenous haemofiltration.²¹ All patients and their legal representatives were informed that clinical and biochemical data concerning disease and treatment were being collected in an electronic database to be available for evaluation of treatment.

Anticoagulant management

During the observation period of fondaparinux bridging therapy, the anticoagulant management was standardised in our department. Unfractionated heparin sodium (UFH) (manufactured at the Department of Clinical Pharmacy of our hospital: 5000 IU/ml) was used for continuous intravenous administration in a fixed dose (10,000 IU/ day) not targeted at a prolongation of the aPTT for heart valve prosthesis thromboprophylaxis. Nadroparin calcium (Fraxiparine) was used for subcutaneous administration for venous thromboprophylaxis: 2850 IU anti-Xa/0.3 ml once daily for a body weight of <100 kg or 3800 IU anti-Xa/0.4 ml once daily for a body weight of >100 kg. Nadroparin was used for anticoagulation of the extracorporeal circuit of CVVH by an intravenous bolus of 2850 IU anti-Xa followed by continuous intravenous administration of 380 IU anti-Xa/h (9120 IU anti-Xa/day). Nadroparin was used for treatment of disseminated intravascular coagulation by continuous intravenous administration of a fixed dose of 3800 IU anti-Xa/day. Coagulation parameters were measured for safety monitoring, but not for targeting of therapy. Trisodium citrate was used for regional anticoagulation of the extracorporeal circuit of CVVH in patients with an increased risk of bleeding.²²

Heparin-induced thrombocytopenia, thrombosis and haemorrhage

We defined thrombocytopenia as a platelet count <100 x $10^9/l$ measured at least twice and lasting for more than 24 hours with exclusion of pseudothrombocytopenia induced by the EDTA phenomenon. A HIT plot depicting the relationship between use of heparin and nonheparin anticoagulants and platelet count against time was made for all patients.

The diagnostic criteria for HIT, as developed by Warkentin and Chong on behalf of the Subcommittee on Platelet Immunology of the Scientific and Standardisation Committee of the ISTH, were used to support our clinical suspicion of HIT and for diagnostic classification.^{3,4}

The four-item scoring system (the 4 T's) according to Warkentin was used for the estimation of pretest probability of HIT and consists of: 1) Thrombocytopenia; 2) Timing of onset of thrombocytopenia; 3) Thrombosis (or other sequelae of HIT); and 4) Other cause for thrombocytopenia apparent. Each item can score 0, 1, or 2 points; a total score of 6 to 8 points is classified as a high pretest probability for HIT, 4 to 5 points as an intermediate pretest probability for HIT, and 0 to 3 points as a low pretest probability for HIT.⁴ The scoring system was recently validated in the intensive care setting.²³

The diagnostic classification system for HIT according to Chong consists of clinical criteria and laboratory tests. The clinical criteria are: thrombocytopenia between 5 to 10 days after starting heparin treatment (3 points), thrombocytopenia between I to 4 days or >II days (I point), exclusion of other causes of thrombocytopenia (2 points), resolution of thrombocytopenia after cessation of heparin (I point), reoccurrence of thrombocytopenia after rechallenge with heparin (I point), and thrombosis (I point). The laboratory tests are: immunoassay positive (2 points), functional assays: two-point system (i.e. measurement of aggregation in the presence of two heparin concentrations) positive (3 points), non-two-point system positive (2 points). If more than one diagnostic test is used, the test with the maximum score is taken for calculation of the total score. A total score of o to 2 points classifies HIT as unlikely, 3 to 4 points as possible, 5 to 6 points as probable, and \geq 7 points as definite.3

Laboratory testing

Testing of HIT was performed in all patients by the direct antibody assay (Asserachrom HPIA Heparin/PF4 antibody ELISA, Stago, Asnière, France) to confirm the presence of antibodies against the heparin-platelet factor 4 complex. To detect possible accumulation of anticoagulant activity, anti-Xa levels (IU/ml) were determined by a chromogenic factor Xa inhibition assay (Coamatic Heparin, Chromogenics, Milan, Italy) calibrated for fondaparinux. Samples for measurement of anti-Xa levels were collected before the start of anticoagulation with fondaparinux and on every treatment day at o8.00 and 18.00 hours. All anti-Xa levels were determined after the observation period of fondaparinux bridging therapy. The prophylactic range was considered to be reflected by anti-Xa levels of 0.2 to 0.4 IU/ml and the therapeutic range by anti-Xa levels of 0.5 to 0.8 IU/ml.

The detection of thromboembolic complications (TEC) was based on regular clinical practice; when symptomatic venous or arterial TEC was suspected, TEC had to be

proven by standard diagnostic imaging techniques such as duplex scanning and spiral CT scanning or by pathological anatomical examination. Remarkably early and/or frequent clotting of extracorporeal circuits and haemofilters, defined as two or more circuit survival times of <12 hours in the presence of a normal functioning central venous access catheter, was regarded as a manifestation of a procoagulant state.

Bleeding complications were classified as clinically important major and clinically important minor bleeds according to Landefeld's Bleeding Severity Index.²⁴ Occult minor bleeding was not analysed separately because this clinical situation often does not represent clinically important bleed. Occult bleeding usually reflects a decrease in the haemoglobin level below a certain trigger level for transfusion upon which erythrocyte concentrates are administered.

Our strategy of transfusion of blood products is restrictive.^{25,26} For erythrocyte concentrate, the transfusion trigger was determined at a haemoglobin level of 4.0 mmol/l for patients <40 years with good cardiopulmonary function, at 4.5 mmol/l for patients 40 to 60 years, at 5.0 mmol/l for patients >60 years and at 5.5 mmol/l for patients >60 years with critical coronary atherosclerosis or severe pulmonary disease. A transfusion trigger of 5.5. mmol/l was used in case of overt bleeding for all patients. For platelet concentrate, the transfusion trigger was set at <10 x 10⁹/l without overt bleeding and at <50 x 10⁹/l in case of a planned percutaneous or surgical intervention. In case of overt bleeding a platelet count of >50 x 10⁹/l was targeted.

Statistical analysis

Descriptive statistics were used. Variables with a normal distribution were expressed as mean and standard deviation and variables with a nonparametric distribution were expressed as median and range. For comparison between variables, Fisher's exact test, repeated measures analysis of variance (ANOVA) and linear regression and correlation were used when appropriate. The level of significance was 0.05. The statistical software packages Epi Info version 5.00 and Primer Biostatistics version 3.0 were used.^{27,28}

RESULTS

From March to August 2003, we treated seven critically ill patients suspected of HIT with fondaparinux. The baseline characteristics are shown in *table 2*. According to the diagnostic classification system, six patients were classified as having an intermediate pretest probability and one patient as having a high pretest probability of HIT with scores between 4 and 7 points. The samples for HIT-antibody testing were taken between day 2 and day 7 after the start of UFH or nadroparin. HIT

The Journal of Medicine

Patient	Sex	Age (years)	APACHE II score (points)	Diagnosis on ICU admission	Calculated endogenous creatinine clearance (ml/min)	Platelet count nadir (x10 ⁹ /l) at start of fondaparinux	Fondaparinux (mg/day; route)	Anti-Xa minimum (IU/ml)	Anti-Xa maximum (IU/ml)
I	F	66	40	Cardiac tamponade due to uraemic hemorrhagic pericarditis	o*	27	2.5 sc	0.2	0.6
2	М	79	14	Re-CABG + MVP	45	56	2.5 iv	0.1	0.5
3	F	59	21	Pneumosepsis (Streptococcus pneumoniae) complicated by MODS	36	23	2.5 sc	0.3	0.6
4	М	50	22	Fasciitis necro- ticans (Group A Streptococcus) complicated by MODS	o*	16	1.25 iv	0{	0{
5	М	62	16	CABG + AVR complicated by postoperative cardiopulmonary arrest	104	26	2.5 iv	0.1	0.2
6	F	73	16	CABG compli- cated by peri- operative myo- cardial infarction	81	117	2.5 sc	0.3	0.5
7	F	80	14	CABG + AVR complicated by MODS	14	31	2.5 iv	0.6	0.6

antibodies appeared to be absent in all patients. Five patients were classified as being unlikely of having HIT and two patients as having possible HIT. Thus, none of the patients needed continuation of treatment for proven HIT. Fondaparinux was stopped and replaced again by UFH or nadroparin.

The platelet count recovered in five patients and did not recover in two patients, both of whom died. One patient died in the ICU due to refractory septic shock with multiple organ failure. The other patient died of postanoxic encephalopathy after readmission to the ICU because of a cardiopulmonary arrest due to late postoperative right haematothorax during UFH therapy following re-CABG and mitral valve annuloplasty. The maximal platelet count in the ICU during UFH or nadroparin therapy before fondaparinux bridging therapy was $146 \pm 151 \times 10^9/l$ (mean \pm standard deviation), the platelet count decreased to a nadir of $42 \pm 35 \times 10^9/l$ in 2 to 5 days, and recovered during fondaparinux bridging therapy followed by UFH or nadroparin to $151 \pm 91 \times 10^9/l$ in 2 to 9 days (repeated measures ANOVA: p=0.078).

The duration of treatment with fondaparinux was 1.8 to 6.5 days. In one patient treated with a lower dose of fondaparinux of 1.25 mg/day, ordered by the responsible intensivist because of earlier postoperative bleeding complications, anti-Xa levels were undetectable. In the other six patients receiving 2.5 mg/day, anti-Xa levels varied from 0.1 to 0.6 IU/ml. Anti-Xa activities showed an initial peak followed by a decrease suggesting that accumulation of anticoagulant activity did not occur (figure 1). We found negative correlations between creatinine clearance and mean anti-Xa-levels (r=-0.86, p=0.028) and between creatinine clearance and maximum anti-Xa-levels (r=-0.77, p=0.072). No TEC occurred. In two patients overt minor bleeding occurred with anti-Xa levels of 0.4 IU/ml in both. A total of 17 units of erythrocyte concentrate, two units of plasma and two units of platelet concentrate were administered in 21 fondaparinux treatment days.

The duration of treatment with UFH and nadroparin per patient varied from 2.0 to 26.9 days with in total 56.8 treatment days. No TEC occurred. In four patients,

The Journal of Medicine

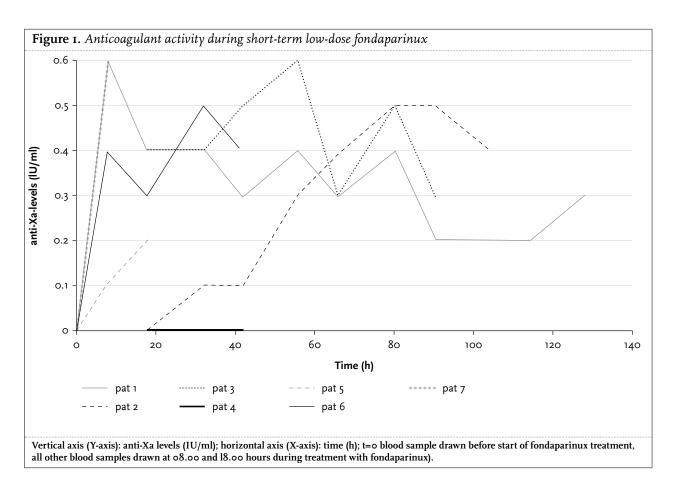

five episodes of major bleeding occurred during the treatment episode before fondaparinux bridging therapy. In two patients, two episodes of major bleeding occurred during the treatment episode after fondaparinux bridging therapy. A total of 61 units of erythrocyte concentrate, 36 units of plasma and 11 units of platelet concentrate were administered in the treatment episode before fondaparinux bridging therapy. A total of ten units of erythrocyte concentrate, one unit of plasma and no units of platelet concentrate were administered in the treatment episode before fondaparinux bridging therapy. A total of ten units of platelet concentrate were administered in the treatment episode after fondaparinux bridging therapy.

There was a significant difference in number and severity of bleeding complications between the episode of anticoagulation with UFH or nadroparin before the start of fondaparinux bridging therapy and the episode of anticoagulation with fondaparinux (5 major and 0 minor bleeds vs 0 major and 2 minor bleeds: Fisher's exact test p=0.048). No significant difference was found between the episode of anticoagulation with fondaparinux and the episode of anticoagulation with UFH or nadroparin after fondaparinux bridging therapy. Transfusion requirements during the three different episodes of anticoagulation differ significantly for erythrocyte concentrates, fresh frozen plasma and platelet concentrates (repeated measures ANOVA: p=0.16, p=0.24 and p=0.16, respectively).

DISCUSSION

Heparin-induced thrombocytopenia is a rare disease and is characterised by the development of thrombocytopenia during treatment with heparin coagulants. The low platelet count is the result of immune-mediated platelet activation and aggregation caused by antibodies directed at the heparin-platelet factor 4 complex. The HIT antibodies are also directed against the heparan sulphate-platelet factor 4 complex in the endothelial glycocalyx resulting in the release of subendothelial tissue factor, which strongly activates the coagulation cascade. So HIT exerts a strong procoagulant state with a high risk of life-threatening venous and arterial thromboembolism. When HIT is seriously suspected, all heparin anticoagulants should be stopped and treatment with nonheparin anticoagulants should be started.

In this small cohort of critically ill patients with thrombocytopenia suspected of HIT, awaiting the laboratory test results to make a final diagnosis of HIT, short-term bridging therapy with fixed low-dose fondaparinux (2.5 mg/ day) resulted in anticoagulant activities in the prophylactic and therapeutic range as measured by anti-Xa levels. Although impairment of endogenous creatinine clearance was associated with higher mean and maximum anti-Xa levels, no accumulation of anticoagulant activity was detected. Dose reduction of the initial treatment to 1.25 mg/ day resulted in undetectable anti-Xa levels in one patient. No TEC occurred during treatment with fondaparinux and treatment with UFH or nadroparin before and after fondaparinux bridging therapy. Despite low platelet counts, overt bleeding was only minor during fondaparinux treatment. We found a significant difference in the number and severity of bleeding complications during treatment with UFH or nadroparin before the start of fondaparinux bridging therapy, but this may well reflect surgery-related bleeding complications. Transfusion requirements did not differ substantially between the different anticoagulation episodes.

Our observation has limitations. Firstly, the small sample of patients limits firm conclusions on the clinical efficacy and safety of bridging therapy with fondaparinux. Large prospective investigations have to elucidate the clinical efficacy and safety of short-term fixed low-dose fondaparinux bridging therapy. Secondly, all patients tested negative for the presence of HIT antibodies and thus HIT was an unlikely cause of the development of thrombocytopenia. The blood samples for HIT antibody testing may have been drawn too early to detect the development of HIT antibodies and repeat testing was not performed. Clearly, other explanations for the low platelet count were present as well, such as loss of platelets due to massive haemorrhage and consumption of platelets due to disseminated intravascular coagulation and treatment with extracorporeal and intravascular devices.²⁹⁻³¹ Sustained treatment with fondaparinux in critically ill patients with proven HIT deserves to be investigated and its anticoagulant activities and clinical efficacy and safety need to be determined. Thirdly, the optimal target for therapeutic anti-Xa levels is unknown. Ideally, target anti-Xa levels should reflect levels of anticoagulation for adequate prevention or treatment of TEC due to HIT at the lower level balanced by a safe treatment with nonheparin alternative anticoagulants without increased bleeding risk at the higher level. Anti-Xa levels between 0.30 and 0.50 IU/ml may be adequate therapeutic target values.

In conclusion, fixed low-dose fondaparinux bridging therapy in critically ill patients suspected of HIT, awaiting definite diagnostic classification, can lead to therapeutic anticoagulant activity. To reduce the risk of bleeding, we ideally advocate determination of anti-Xa levels to detect possible accumulation of anticoagulant activity, especially in patients with renal insufficiency. In daily clinical practice in the ICU, suspicion of HIT occurs regularly leading to the need to make important diagnostic and therapeutic decisions. A possible role for bridging therapy with low-dose fondaparinux in this complex clinical context remains to be elucidated in future investigations.

PRESENTATION

The content of this article was presented at the 17th Annual Congress of the European Society of Intensive Care Medicine, 10 to 13 October 2004, Berlin, Germany and was published as an abstract in Intensive Care Medicine (Koole MA, Wester JPJ, Bosman RJ, et al. Efficacy and safety of fondaparinux sodium in the critically ill. Intensive Care Med 2004; 30(Suppl1): S88,P332).

REFERENCES

- Wester JPJ, Leyte A, Porcelijn L, et al. The diagnosis and the estimated incidence of heparin-induced thrombocytopenia in the critically ill according to the ISTH SSC criteria (abstract). J Thromb Haemost 2005;3(Supplement 1):P0314.
- Warkentin TE, Cook DJ. Heparin, low molecular weight heparin, and heparin-induced thrombocytopenia in the ICU. Crit Care Clin 2005;21:513-29.
- Chong BH, Chong JJH. Heparin-induced thrombocytopenia. Expert Rev Cardiovasc Ther 2004;2:547-59.
- 4. Warkentin TE. Heparin-induced thrombocytopenia. Diagnosis and management. Circulation 2004;110:e454-8.
- 5. Magnani HN. Heparin-induced thrombocytopenia (HIT): An overview of 230 patients treated with Orgaran (Org 10172). Thromb Haemost 1993;70:554-61.
- Lubenow N, Eichler P, Lietz T, Greinacher A, for the HIT Investigators Group. Lepirudin in patients with heparin-induced thrombocytopenia – results of the third prospective study (HAT-3) and a combined analysis of HAT-1, HAT-2, and HAT-3. J Thromb Haemost 2005;3:2428-36.
- Wester JPJ, ten Cate J, Oudemans-van Straaten HM, Bosman RJ, van der Spoel JI, Zandstra DF. Lepirudin anticoagulation in critically ill patients with (suspected) heparin-induced thrombocytopenia and thrombosis (abstract). J Thromb Haemost 2003;1(Suppl 1):P1907.
- Kodityal S, Nguyen PH, Kodityal A, Shere J, Hursting MJ, Rice L. Argatroban for suspected heparin-induced thrombocytopenia: contemporary experience at a large teaching hospital. J Intensive Care Med 2006;21:86-92.
- Williamson DR, Boulanger I, Tardif M, Albert M, Gregoire G. Argatroban dosing in intensive care patients with acute renal failure and liver dysfunction. Pharmacotherapy 2004;24:409-14.
- Bauer KA, Hawkins DW, Peters PC, et al. Fondaparinux, a synthetic pentasaccharide: the first in a new class of antithrombotic agents the selective factor Xa inhibitors. Cardiovascular Drug Review 2002;20:37-52.
- Faaij RA, Burggraaf J, Schoemaker HC, Stiekema J, Siegert C, Cohen AF. The influence of renal function on the pharmacokinetics (PK) and pharmacodynamics of the novel antithrombotic agent Org31540/ SR90107A (abstract). Br J Clin Pharmacol 1998;45:211P-2P.
- 12. Savi P, Chong BH, Greinacher A, et al. Effect of fondaparinux on platelet activation in the presence of heparin-dependent antibodies: a blinded comparative multicenter study with unfractionated heparin. Blood 2005;105:139-44.
- 13. Warkentin TE, Cook RJ, Marder VJ, et al. Anti-platelet factor 4/heparin antibodies in orthopedic surgery patients receiving antithrombotic prophylaxis with fondaparinux or enoxaparin. Blood 2005;106:3791-6.
- 14. Bijsterveld NR, Moons AH, Boekholdt SM, et al. Ability of recombinant factor VIIa to reverse the anticoagulant effect of the pentasaccharide fondaparinux in healthy volunteers. Circulation 2002;106:2550-4.
- 15. D'Amico E, Villaça PR, Gualandro SFM, Bassitt RP, Chamone DAF. Successful use of Arixtra® in a patient with paroxysmal nocturnal hemoglobinuria, Budd-Chiari syndrome and heparin-induced thrombocytopenia. J Thromb Haemost 2003;1:2452-3.

Wester, et al. Low-dose fondaparinux in suspected HIT in the ICU.

The Journal of Medicine

- Parody R, Oliver A, Souto JC, Fontcuberta J. Fondaparinux (Arixtra[®]), as an alternative anti-thrombotic prophylaxis when there is hypersensitivity to low molecular weight and unfractionated heparins. Haematologica 2003;88:(11)ECR32.
- 17. Harenberg J, Jörg I, Fenyvesi T. Treatment of heparin-induced thrombocytopenia with fondaparinux. Haematologica 2004;89:1017-8.
- Kuo KHM, Kovacs MJ. Successful treatment of heparin induced thrombocytopenia (HIT) with fondaparinux. Thromb Haemost 2005;93:999-1000.
- Sideris SK, Bonios MJ, Eftihiadis EE, et al. Severe thrombocytopenia after heparin therapy in a patient with unstable angina and recent stent implantation. Hellenic J Cardiol 2005;46:242-6.
- Haase M, Bellomo R, Rocktaeschel J, et al. Use of fondaparinux (ARIXTRA) in a dialysis patient with symptomatic heparin-induced thrombocytopaenia type II. Nephrol Dial Transplant 2005;20:444-6.
- Oudemans-van Straaten HM, Bosman RJ, van der Spoel JI, Zandstra DF. Outcome of critically ill patients treated with intermittent high-volume haemofiltration: a prospective cohort analysis. Intensive Care Med 1999;25:814-21.
- 22. Oudemans-van Straaten HM, Wester JPJ, de Pont ACJM, Schetz MRC. Anticoagulation strategies in continuous renal replacement therapy: can the choice be evidence based? Intensive Care Med 2006;32:188-202.
- Lo GK, Juhl D, Warkentin TE, Sigouin CS, Eichler P, Greinacher A. Evaluation of pretest clinical score (4 T's) for the diagnosis of heparininduced thrombocytopenia in two clinical settings. J Thromb Haemost 2006;4:759-65.

- 24. Landefeld CS, Anderson PA, Goodnough LT, et al. The bleeding severity index: validation and comparison to other methods for classifying bleeding complications of medical therapy. J Clin Epidemiol 1989;42:711-8.
- 25. Hebert PC, Wells G, Blajchman MA, et al. and the Transfusion Requirements in Critical Care Investigators for the Canadian Critical Care Trials Group. A multicenter, randomized, controlled clinical trial of transfusion requirements in critical care. N Engl J Med 1999;340:409-17.
- Hebert PC, Yetisir E, Martin C, et al. Is a low transfusion threshold safe in critically ill patients with cardiovascular diseases? Crit Care Med 2001;29:227-34.
- Dean AD, Dean JA, Burton AH, Dicker AC. Epi Info, Version 5: a word processing, database, and statistics program for epidemiology on microcomputers. USD, Incorporated, Stone Mountain, Georgia, 1990.
- 28. Glantz SA. Primer of biostatistics : the program (version 3.0). McGraw-Hill, Inc. 1990.
- 29. Taylor Jr FB, Toh C-H, Hoots WK, Wada H, Levi M, on behalf of the Scientific Subcommittee on Disseminated Intravascular Coagulation (DIC) of the International Society on Thrombosis and Haemostasis (ISTH). Towards definition, clinical and laboratory criteria, and a scoring system for disseminated intravascular coagulation. Thromb Haemost 2001;86:1327-30.
- Vonderheide RH, Thadhani R, Kuter DJ. Association of thrombocytopenia with the use of intra-aortic balloon pumps. Am J Med 1998;105:27-32.
- Mulder J, Tan HK, Bellomo R, Silvester W. Platelet loss across the hemofilter during continuous hemofiltration. Int J Artif Organs 2003;26:906-12.

Wester, et al. Low-dose fondaparinux in suspected HIT in the ICU.

Embolisation of hydatid cysts in the pulmonary artery presenting with haemoptysis

O.K. Aribas^{1*}, F. Kanat², E. Turk-Aribas³, I. Erayman⁴, T. Yuksek⁴

Departments of 'Thoracic Surgery, ²Chest Diseases, ³Infectious Diseases and ⁴Cardiovascular Surgery, Meram Medical School, Selcuk University, Gogus Cerrahisi Anabilim Dali, 42080 Meram-Konya, Turkey, ^{*}corresponding author: tel.: +90 3322236844, fax.: +90 3322236643, e-mail: olgun@selcuk.edu.tr

ABSTRACT

A 49-year-old female patient who had undergone surgery for hepatic echinococcosis five years previously was admitted with haemoptysis. MRI angiography showed total occlusion of the left inferior pulmonary artery. Echocardiography showed no pulmonary hypertension. The patient underwent pneumonectomy and cysts in the left pulmonary artery were observed. Pulmonary artery involvement should be considered in patients who have undergone hepatic cyst surgery if haemoptysis is the first presenting symptom, especially in endemic regions for hydatidosis.

KEYWORDS

Hydatid disease, pneumonectomy, pulmonary arteries, pulmonary embolism

INTRODUCTION

Hydatid disease, resulting from the larval stage of *Echinococcus granulosus* in the intermediate host, develops in the liver in 60% of cases and in the lungs in 25%. The heart is the most common site in the cardiovascular system (0.02 to 2%). Most common cardiac localisations are the left ventricle wall (60%), followed by the right ventricle (10%), pericardium (7%), atrium (6%) and interventricular septum (4%).¹ Pericardial complications have only been reported in 2.1% of pulmonary hydatid cysts.² Hydatid cysts may seldom develop within pulmonary arteries after ruptured cardiac or hepatic cysts. We report a patient with multiple hydatid cysts within the pulmonary arteries that necessitated left pneumonectomy. We believe that there are no previous reports of similar patients treated by lung resection in the literature.

CASE REPORT

We present a 49-year-old female patient with haemoptysis. Her past history revealed surgery for a hepatic hydatid cyst five years previously, which was performed elsewhere. Physical examination was unremarkable except for rales on the left lung. Chest X-ray revealed left hilar enlargement, and a right paracardiac pulmonary nodule. Chest CT disclosed a cystic mass lesion lying within and obliterating the left main pulmonary artery, widespread tubular dilatation and peribronchial thickening in the left lower lobe bronchi and two small nodules in the right lower lobe. Chest MRI revealed septated cystic lesions in the left main pulmonary artery and MRI angiography showed an amputed left inferior pulmonary artery (figure 1). Ventilation-perfusion lung scan confirmed a perfusion defect in the left lower lobe. Echocardiography was normal. The patient underwent left pneumonectomy for irreversible pulmonary arterial wall and parenchymal destruction under total circulatory arrest. Numerous intact or ruptured hydatid cysts were observed on dissecting the pulmonary artery (figure 2). The intimal destruction was prominent in the dilated and thinned pulmonary artery wall. Albendazole treatment was given to the patient for the remaining small cysts on the right side. The patient was free of symptoms after eight months of follow-up.

DISCUSSION

The establishment of hydatid cysts within pulmonary arteries is usually the result of pulmonary embolisation, the source of which is either a cardiac or rarely a hepatic cyst. Cardiac cysts, especially those localised on the right side, are identified as a clinical entity because of the severe preoperative and intraoperative complications.³ The rupture of right-sided cardiac cysts is responsible for the pulmonary artery localisation of hydatid cysts.⁴ The majority of

The Journal of Medicine

Figure 1: A. Chest MRI scan showing septated cystic lesions (white arrow) in the left main pulmonary artery. **B.** MRI angiography showing total occlusion of the left inferior pulmonary artery.

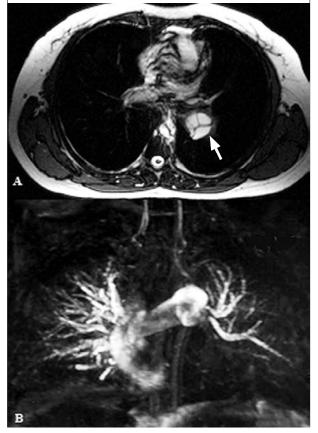

Figure 2: Numerous intact or ruptured hydatid cysts (C) within the pulmonary artery (PA) after pulmonary artery dissection in resected specimen.

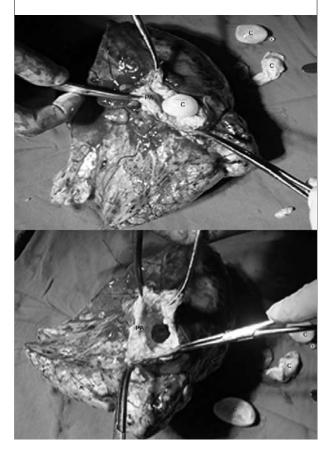

pulmonary hydatid cysts are secondary cysts that arise from pulmonary embolisation of ruptured hepatic cysts near the hepatic vein or the neighbouring inferior vena cava. In these cases, the rupture site is very small and even contrast cavography fails to visualise the site. If the rupture is extensive, the embolism may be massive and thus fatal. Such intraoperative rupture examples have been reported in the literature.5 Wherever the primary focus, hydatid cyst embolism into the pulmonary artery is rarely encountered. In our patient, it is obvious that the primary origin is the liver. Hydatid embolism is clinically classified into three groups: 1) acute fatal cases, 2) subacute pulmonary hypertensive cases that result in death within a year after diagnosis, and 3) chronic pulmonary hypertensive cases.⁶ Our case was totally different from those previously described in that no pulmonary hypertension was determined, although the left lower lobe parenchyma was affected and the main pulmonary artery showed fusiform dilatation due to intimal degeneration. The hydatid obstruction was entirely caused by the cysts or daughter vesicles without accompaniment of any clotting or local thrombosis.

Morbidity is due to cyst rupture with or without anaphylaxis, cyst infection, obstruction caused by progressive growth of the cyst and/or the dysfunction of involved organ. Sudden deaths have been reported among asymptomatic cases and even during hydatid surgery.5 Such patients may be asymptomatic for a long time since the cyst grows slowly within pulmonary artery and thus pulmonary perfusion is maintained via the bronchial arteries. Both spiral CT and MRI angiography clearly disclose cystic occlusion of the pulmonary artery and its branches as happened in our case.4.7 Surgical intervention is the primary treatment. Embolectomy and/or enucleation are often the preferred surgical options. Off-pump surgery is mandatory except for distal localisations in the pulmonary artery and its branches.1-7 The degree of the degenerative changes in the arterial wall, proximal or distal localisations of the pulmonary artery occlusion and irreversible parenchymal changes are the factors influencing selection of the operative procedure. We were obliged to perform pneumonectomy in this patient since the hydatid emboli adherent to the artery had caused downward aneurysmatic dilatation beginning from the proximal part of left main pulmonary artery as

Aribas, et al. Hydatid cyst embolisation.

a result of intimal degeneration and leading to chronic pulmonary destruction. By-pass surgery was preferred to prevent hydatid dissemination to the contralateral lung. As the disease occurred after hepatic surgery, it is clear that during surgery to remove hepatic hydatid cysts located deep or within the neighbourhood of hepatic venous structures, the following measures should be taken to avoid a situation such as in our case: 1) inferior vena cava should be clamped; 2) no hepatic traction should be performed and when needed cavo-caval by-pass may be carried out; 3) interventional procedures (by gastroenterologists or radiologists) should be avoided, and 4) surgery should be performed in centres where extracorporeal surgery is possible.⁵ Such patients should be treated with albendazole due to the disseminated hydatidosis.⁷

In conclusion, although it is rare, pulmonary artery involvement must be taken into consideration in patients who have undergone hepatic cyst surgery if haemoptysis is the first presenting symptom, especially in endemic regions for hydatidosis.

R E F E R E N C E S

- Ben-Ismail M, Fourati M, Bousnina A, Zouari F, Lacronique J. Hydatid cyst of the heart. Apropos of 9 cases. Arch Mal Coeur Vaiss 1977;70:119-27.
- 2. Aribas OK, Kanat F, Gormus N, Turk E. Pleural complications of hydatid disease. J Thorac Cardiovasc Surg 2002;123:492-7.
- Gormus N, Yeniterzi M, Telli HH, Solak H. The clinical and surgical features of right-sided intracardiac masses due to echinococcosis. Heart Vessels 2004;19:121-4.
- Odev K, Acikgozoglu S, Gormus N, Aribas OK, Kiresi DA, Solak H. Pulmonary embolism due to cardiac hydatid disease: imaging findings of unusual complication of hydatid cyst. Eur Radiol 2002;12:627-33.
- Rothlin MA. Fatal intraoperative pulmonary embolism from a hepatic hydatid cyst. Am J Gastroenterol 1998;93:2606-7.
- Kardaras F, Kardara D, Tselikos D, et al. Fifteen year surveillance of echinococcal heart disease from a referral hospital in Greece. Eur Heart J 1996;17:1265-70.
- 7. Yague D, Lozano MP, Lample C, Nunez ME, Sanchez F. Bilateral hydatid cyst of pulmonary arteries: MR and CT findings. Eur Radiol 1998;8:1170-2.

Aribas, et al. Hydatid cyst embolisation.

Intact germinal layer of liver hydatid cysts removed after administration of albendazole

A. Manouras^{*}, M. Genetzakis, E.E. Lagoudianakis, A. Papadima, C. Triantafillou, P.V. Kekis, K. Filis, V. Katergiannakis

Department of General Surgery, First Department of Propaedeutic Surgery, Hippocrateion Hospital, Athens Medical School, Q. Sophia 114, 11527, Athens, Greece, *corresponding author: tel.: +30 6977304422, fax.: +30 2107707574, e-mail: amanouras@hippocratio.gr

ABSTRACT

Background: Hydatid disease is a common health problem especially in Mediterranean and sheep-farming countries, caused by infection with the metacestode stage of the tapeworm *Echinococcus*. The liver is the most frequent primary site of *Echinococcus granulosus* infection in humans. Surgery remains the main treatment modality for cystic hepatic hydatid disease, with complete resection of the germinal layer being of major importance for recurrence. Perioperative administration of albendazole has been reported to improve surgical outcome but the results are controversial. We report here our observations on the usefulness of preoperative chemotherapy in surgical outcome in terms of morbidity and recurrence.

Methods: Five patients with complex liver hydatid cysts received 28 days of albendazole prior to partial cystectomy. Radiological examinations with computed tomography and ultrasound and surgical outcome were used to assess the efficacy of the regimen.

Results: Three patients underwent a complete removal of the germinal layer of the cyst and there were no cases of biliary fistula in these patients. There were no relapses in any of the patients at 12 months' follow-up.

Conclusions: Preoperative use of medical therapy consisting of albendazole facilitates complete resection of the germinal layer by detaching it from the laminar layer, thus reducing not only the recurrence rates but also the postoperative complications, especially bilious fistulas.

KEYWORDS

Liver hydatidosis, albendazole, biliary fistula

INTRODUCTION

Echinococcal cystic disease is caused by infection with the tapeworm *Echinococcus granulosus*. In the liver, the most frequent primary site, an active cyst wall consisting of an innermost single cell germinal layer (endocyst) and a thicker gelatinous laminar acellular layer (ectocyst) is formed. An outermost reactive fibrous layer of liver parenchyma, called the pericyst, surrounds the active cyst. The germinal layer produces the hydatid fluid and small secondary cysts known as brood capsules. Protoscolices are produced within the brood capsules over time. The detached brood capsules and protoscolices form the hydatid sand, with potential infectious features. Fragmentation of the germinal layer and brood capsules results to the daughter cysts.^{1,2}

Surgery is the mainstay of treatment for cystic hepatic disease. Surgical options include the radical operations of hepatectomy and pericystectomy and the more conservative ones such as partial cystectomy.

The ideal surgical procedure should effectively deal with the parasite and the residual cavity with the minimal morbidity and mortality.³ There is a continuing debate over the appropriate surgical procedure for the treatment of hepatic echinococcal disease, and the role of antiparasitic chemotherapy as an adjunct to surgery has not been clarified either.

We report on the surgical outcome of five patients with complex echinococcal cysts of the liver who received albendazole preoperatively, followed by computed tomography evaluation of the cyst status prior to surgery. Furthermore, based on our findings, we advocate that preoperative administration of antiparasitic chemotherapy facilitates the surgical treatment and possibly reduces postoperative complications, particularly biliary fistulas.

MATERIAL AND METHODS

From 2003 to 2005 five patients, three men and two women, presented with liver hydatid disease. All five cases had either complex or relapsing hydatid cysts. The diagnosis was based on radiological imaging and clinical history, while serological tests were also performed.

Informed consent was acquired from all patients. Afterwards, albendazole was administered for a specific period of 28 days, at a dose of 10 mg/kg/day, orally, in two doses a day. Evaluation of the medical treatment was performed by radiological investigation with abdominal CT scan prior to surgical intervention. Complete blood count analysis and liver function tests were assessed weekly.

The surgical procedure performed in all these patients was partial cystectomy. After isolation of the cyst with gauzes irrigated with 25% NaCl solution, the cyst was punctured with a trocar suction device. The cyst was then filled with 25% NaCl solution and reaspirated. The contents of the cyst were removed with forceps, suction or a spoon and afterwards the germinal layer was removed with forceps. The cyst cavity was again filled with the scolicidal solution. Finally the cyst cavity was inspected for bile leaks that are oversewn. We did not perform any obliteration of the cyst cavity and two drains were inserted before abdominal closure. A latex drain was positioned inside the cyst cavity and a Jackson-Pratt drain was placed in the proximity of the lesion.

The cyst contents were sent for pathological evaluation, which verified the diagnosis. However, no assessment of the germinal layer or scolices viability was performed.

Radiological examinations evaluated the status of the germinal membrane, with the detachment of the membrane as the sign of good response to medical therapy. Other objective evidence of cyst response to chemotherapy, such as solidification or calcification, disappearance of the cyst, egg shell-like calcification of cyst wall, improved volumetric reduction, splitting or floating signs were also recorded. Finally, complications in the 30 days after surgery were recorded and follow-up examination was performed at 12 months postoperatively.

RESULTS

The mean age of our patients was 68 years, with a range from 47 to 78 years (*table 1*). Clinical findings included upper abdominal pain or palpable mass and hepatomegaly. Fever and loss of appetite were accompanying symptoms. The cysts averaged 8.3 cm in diameter, ranging from 7 to 12 cm (*table 1*). No patients discontinued treatment due to drug side effects such as abdominal pain, nausea, vomiting, and increased hepatic transaminases.

The cysts were located in the right lobe in two patients and in the left lobe in one patient. Both liver lobes were affected in two of the patients. Three cases had a single cyst while multiple cysts were documented in the others (*table 1*).

After completion of the medical treatment, computed tomography showed partial detachment of the germinal layer in three of our patients (*figure 1*). Other radiological evidence implying cyst response to chemotherapy was not observed. These findings are to be expected since calcifications are usually seen after three months of successful treatment and changes in size are evident with even more prolonged regimens.⁴

There was no radiological evidence of response to medical treatment in the other two patients.

During surgery complete removal of an intact germinal layer was performed in three patients (*figure 2*) while in the remaining two patients the germinal layer was partially removed by repeated traction with forceps and forceful evacuation with a spoon.

There were no biliary fistula recorded in the patients with the intact removal of the germinal layer, while in one patient with partial removal of the germinal layer a low output biliary fistula (>50 ml bile per day) was evident on the fourth postoperative day. Resolution of the bile leak was

Tab	Table 1. Summary of observations								
No.	Age	Cyst size	Location segments	Number of cysts	Preoperative, postchemotherapy CT findings	Intraoperative observations	Complications	Recurrence 12 months	
Ι.	47	7x5 4x3	IV, V, VIII	2	Partial detachment of the germinal layer	Complete removal of the germinal layer	Infection	No	
2.	76	12x8	IV, V, VIII	I	Partial detachment of the germinal layer	Complete removal of the germinal layer	Atelectasis	No	
3.	65	8.3x6 3.5x3 4,5x3	VII, VIII	3	No	Partial removal of the germinal layer	No	No	
4.	78	7.8x5	III	I	Partial detachment of the germinal layer	Complete removal of the germinal layer	No	No	
5.	68	8.6x4,2	V,VIII	I	No	Partial removal of the germinal layer	Biliary fistula	No	

The Journal of Medicine

Figure 1. Abdominal computed tomography demonstrates partial detachment of the germinal layer of a liver hydatid cyst in a patient after 28 days of preoperative administration of albendazole

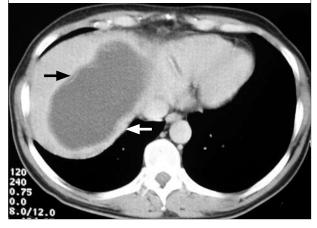

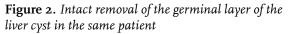

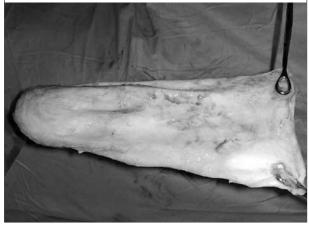

accomplished after the insertion of a nasobiliary catheter on the 13th postoperative day.

Infection of the residual cyst complicated the progress of a patient with intact removal of the germinal layer which was successfully treated by removal of the drain and antibiotics. We attributed this complication to the presence of a long-standing foreign body (drain) inside the cyst cavity, since repeated ultrasound examinations failed to show any fluid collections and the infection resolved with removal of the drain.

There were no relapses at 12 months of follow-up.

DISCUSSION

Chemotherapy consists of the benzimidazoles, mebendazole and albendazole. Benzimidazoles inhibit the assembly of tubulin into microtubules, thus impairing glucose absorption through the wall of the hydatid parasite. This causes glycogen depletion and degeneration of the endoplasmic reticulum and mitochondria of the germinal layer of the metacestode, and results in an increase in lysosomes and subsequent cellular death.^{5,6} However, recurrence rates after medical treatment alone can be as high as 80%, rendering this option nonviable as sole therapy.^{7,8} Thus, it should be used only as a supplementary therapy, in combination with a drainage procedure, either surgery or the PAIR procedure.

With regards to cystic liver disease, chemotherapy is indicated for patients unfit for surgery, when there is difficulty in reaching the lesion, if patients refuse to undergo surgery, advanced age, pregnancy, severe comorbidity, multiple cysts difficult to access, dead cysts either partially or totally calcified, very small cysts, and in some highly endemic regions where waiting lists are long and there is a lack of adequate medical facilities or experienced staff.^{9,10}

Medical therapy is also combined with surgery to preoperatively decrease the size of the cysts and reduce postoperative recurrences.^{11,12}

Albendazole is more effective than mebendazole, because its pharmacokinetic profile leads to higher serum and cyst fluid concentrations.¹³ It has been also used pre- and postoperatively to avoid relapses in case of both multiple and large cysts.⁴⁻¹⁴ The success of the treatment is based upon the capacity of the drug to operate on the germinal layer and the protoscolices of the hydatid cyst interior at adequate concentrations for sufficient periods. Albendazole sulphoxide penetrates the cyst membrane and reaches the hydatid fluid, being calculated at 13 to 22% of the serum concentration.¹³ Thus, parasite structures, protoscolices, and germinal layer are reached by albendazole's active form.^{15,16} However, efficacy seems to be correlated more with the duration of therapy than with the serum or cyst levels achieved.⁶

Although the majority of the reports state that preoperative administration of albendazole reduces the recurrence of the cystic echinococcal disease,11,12,17-19 in the report by Mentes et al. albendazole pretreatment failed to show any advantage.20 Furthermore, reports addressing cyst and protoscolice viability provided conflicting data. Firstly, Moris et al. reported that 10 mg/kg/day for a month resulted in sterilisation of 93.75% of the cysts studied.²¹ Additional reports support these findings.^{11,12,22} When viability is assessed by radiological appearance, albendazole therapy leads to an improvement in the appearance of the cyst in approximately 75 to 85% of patients.²³⁻²⁷ On the other hand, Manterola et al. reported only a 40% success rate for the preoperative regimen in sterilising the cyst.^{28,29} He has also reported that there was no association between the concentration of albendazole in the hydatid fluid and the viability of the scolices.²⁹

The optimal duration of the drug is also controversial. Preoperative treatment with albendazole, ranging from one to three months in duration, has been clearly shown to reduce recurrence when cyst spillage, partial cyst removal or biliary rupture has occurred.^{II,I7} Although in the majority of reports albendazole is administered for a month or longer,^{II,I8,30} successful results have been documented with shorter periods in association with the PAIR procedure.^{31,32}

So, to achieve improved results, the combined preoperative chemotherapy of albendazole and praziquantel seems promising.³³ Cobo *et al.* used the combination regimen in 26 patients and compared the results with albendazole monotherapy.³⁴ They found that the combined treatment resulted in significantly higher sterilisation rates and higher albendazole sulphoxide levels in the serum and the cyst fluid than monotherapy. Moreover, the combination regiment did not show higher morbidity than monotherapy.

Albendazole has low toxicity and no apparent cumulative effect, thus is considered safe and effective. In systemic administration, the side effects are minimal, dose-dependent and reversible.^{4,18} Haematological toxicities and hepatic dysfunction are the most frequent and serious side effects. Gastrointestinal symptoms (nausea, abdominal pain), alopecia and rash may develop. None of the patients in our series discontinued treatment due to drug side effects, but in more prolonged regimens close monitoring of haematological parameters and hepatic function is essential.²⁹

Surgery is the mainstay of treatment, with unroofing (partial cystectomy) and external drainage of the cyst the most frequently performed technique. Apart from partial cystectomy, total pericystectomy and hepatic resections are commonly performed surgical procedures. The goals of surgery in hydatid disease are to inactivate the cestode parasites, evacuate the cyst cavity, remove the germinal layer, and obliterate the residual cavity.35 An overall recurrence rate of 4.5% at a median of 4.5 years, regardless the surgical technique followed, has been reported.36 Disadvantages of cyst drainage include spillage into the peritoneal cavity, causing a high rate of recurrence, bleeding and damage to bile ducts in close proximity to the cyst wall, as the cyst's contents are manually removed. These complications constitute potential risks, especially in case of complex hydatid liver cysts, such as those >10 cm in diameter, especially if associated with multiple daughter cysts, superficially located single cysts at high risk of rupture and complicated cysts such as those accompanied by infection, compression or obstruction. Completing resection of the whole germinal layer without any spillage is obviously of major importance to reduce the recurrence rate.

We advocate that preoperative use of albendazole facilitates complete resection of the germinal layer by detaching it from the outer cover of the ectocyst. In three out of five patients, ultrasound and abdominal CT scan conducted after completion of the medical therapy, just before surgical intervention, clearly showed detachment of the germinal from the laminar layer. Moreover, we advocate that albendazole also acts by lessening tension and detaching the germinal layer for easier cyst removal.^{12,16} Thus, during unroofing and drainage of the cysts, complete resection of the germinal layer as a whole was achieved without any spillage or partial excision. Furthermore, complete and easy removal of the germinal layer helps to prevent rupture of the small biliary ducts in close proximity to the pericyst and thus postoperative biliary leakage. No external biliary fistulas were observed in these three cases where complete excision of the germinal layer was accomplished. Thus, we suggest that further studies should be conducted to ascertain whether preoperative administration of albendazole or combined with praziguantel, reduces morbidity, especially the postoperative rate of persistent postoperative biliary fistula and recurrences.

If established, this fact could be explained by the detachment of the germinal from the laminar layer of the cyst due to albendazole action that facilitates its excision without rupture of minor biliary ducts adjoining the pericyst.

REFERENCES

- Rogan MT, Hai WY, Richardson R, Zeyhle E, Craig PS. Hydatid cysts: does every picture tell a story? Trends Parasitol 2006;22:431-8.
- Filippou D, Tselepis D, Filippou G, Papadopoulos V. Advances in Liver Echinococcosis: Diagnosis and Treatment. Clin Gastroenterol Hepatol 2006 Dec 5; [Epub ahead of print].
- Smego RA Jr, Sebanego P. Treatment options for hepatic cystic echinococcosis. Int J Infect Dis 2005;9:69-76.
- Senyüz FO, Yesildagi E, Celayir S. Albendazole Therapy in the Treatment of Hydatid Liver Disease. Surg Today 2001;31:487-91.
- Schantz PM, Van den Bossche H, Eckert J. Chemotherapy for larval echinococcosis in animals and humans: report of a workshop. Z Parasitenkd 1982;67:5-26.
- Franchi C, Di Vico B, Teggi A. Long-term evaluation of patients with hydatidosis treated with benzimidazole carbamates. Clin Infect Dis 1999;29:304-9.
- Safioleas M, Misiakos E, Manti C, Katsikas D, Skalkeas G. Diagnostic evaluation and surgical management of hydatid disease of the liver. World J Surg 1994;18:859.
- Dziri C, Haouet K, Fingerhut A. Treatment of hydatid cyst of the liver: where is the evidence? World J Surg 2004;28:731-6.
- Pawlowski ZS, Eckert J, Vuitton D, et al. Echinococcosis in humans: clinical aspects, diagnosis and treatment. In: Eckert J, Gemmell MA, Meslin FX, Pawlowski Z (eds) WHO/OIE Manual on echinococcosis in humans and animals: a public health problem of global concern. World Organisation for Animal Health and World Health Organisation, 2001, Paris, France, pp 20-71.
- 10. Saimot AG. Medical treatment of liver hydatidosis. World J Surg 2001;25:15-20.
- Turkcapar AG, Ersoz S, Gungor C, Aydinuraz K, Yerdel MA, Aras N. Surgical treatment of hepatic hydatidosis combined with perioperative treatment with albendazole. Eur J Surg 1997;163:923-8.

- Aktan AO, Yalin R. Preoperative albendazole treatment for liver hydatid disease decreases the viability of the cyst. Eur J Gastroenterol Hepatol 1996;8:877-9.
- 13. El-On J. Benzimidazole treatment of cystic echinococcosis. Acta Trop 2003; 85:243-52.
- 14. Morris DL, Chinnery JB, Georgiou G. Penetration of albendazole sulphoxide into hydatid cysts. Gut 1987;28:75-80.
- Garcõa-Llamazares JL, Alvarez de Felipe AI, Redondo Cardena PA, Prieto Fernandez JG. Echinococcus granulosus:membrane permeability of secondary hydatid cysts to albendazole sulfoxide Parasitol Res 1998;84:417-20.
- Erzurumlu K, Hokelek M, Gonlusen L, Tas K, Amanvermez R. The effect of albendazole on the prevention of secondary hydatidosis. Hepatogastroenterology 2000;47:247-50.
- Tsimoyiannis EC, Siakas P, Moutesidou KJ, Karayianni M, Kontoyiannis DS, Gossios KJ. Perioperative benzimidazole therapy in human hydatid liver disease. Int Surg 1995;80:131-3.
- Polat C, Dervisoglu A, Hokelek M, et al. Dual treatment of albendazole in hepatic hydatidosis: New therapeutic modality in 52 cases. J Gastroenterol Hepatol 2005;20:421-5.
- 19. Pelaez V, Kugler C, Correa D, et al. PAIR as percutaneous treatment of hydatid liver cysts. Acta Trop 2000;75:197-202.
- Mentes A, Yalaz S, Killi R, Altuntas N, Poubagher A, Yazar S. The effect of albendazole in the treatment of liver hydatidosis. Turk J Surg 1997;13(Addendum): 9. (in Turkish)
- 21. Morris DL. Pre-operative albendazole therapy for hydatid cyst. Br J Surg 1987;74:805-6.
- 22. Smego DR, Smego RA Jr. Hydatid cyst: preoperative sterilization with mebendazole. South Med J 1986;79:900-1.
- 23. Todorov T, Vutova K, Mechkov G, Petkov D, Nedelkov G, Tonchev Z. Evaluation of response to chemotherapy of human cystic echinococcosis. Br J Radiol 1990;63:523-31.
- 24. Vutova K, Mechkov G, Vachkov P, Petkov R, Georgiev P, Handjiev S, Ivanov A, Todorov T. Effect of mebendazole on human cystic echinococcosis: the role of dosage and treatment duration. Ann Trop Med Parasitol 1999;93:357-65.

- Todorov T, Vutova K, Petkov D, Mechkov G, Kolev K. Albendazole treatment of human cystic echinococcosis. Trans R Soc Trop Med Hyg 1988;82:453-9.
- 26. Horton RJ. Albendazole in treatment of human cystic echinococcosis: 12 years of experience. Acta Trop 1997;64:79-93.
- 27. Luchi S, Vincenti A, Messina F, Parenti M, Scasso A, Campatelli A. Albendazole treatment of human hydatid tissue. Scand J Infect Dis 1997;29:165-7.
- 28. Manterola C, Oberg C, Soto O, et al. Scolex viability of human liver hydatid cysts. Rev Chil Cir (Chile) 2000;52:471-6.
- Manterola C, Mansilla JA, Fonseca F. Preoperative albendazole and scolices viability in patients with hepatic echinococcosis. World J Surg 2005;9:750-3.
- Morris DL, Chinnery JB, Hardcastle JD. Can albendazole reduce the risk of implantation of spilled protoscoleces? An animal study. Trans R Soc Trop Med Hyg 1986;80:481-4.
- 31. Aygun E, Sahin M, Odev K, et al. The management of liver hydatid cysts by percutaneous drainage. Can J Surg 2001;44:203-9.
- Yorganci K, Sayek I. Surgical treatment of hydatid cysts of the liver in the era of percutaneous treatment. Am J Surg 2002;184:63-9.
- Yasawy MI, al Karawi MA, Mohamed AR. Combination of praziquantel and albendazole in the treatment of hydatid disease. Trop Med Parasitol 1993;44:192-4.
- 34. Cobo F, Yarnoz C, Sesma B, et al. Albendazole plus praziquantel versus albendazole alone as a pre-operative treatment in intra-abdominal hydatisosis caused by Echinococcus granulosus. Trop Med Int Health 1998;3:462-6.
- Buttenschoen K, Carli Buttenschoen D. Echinococcus granulosus infection: the challenge of surgical treatment. Langenbecks Arch Surg 2003;388:218-30.
- Gil-Grande LA, Rodriguez-Caabeiro F, Prieto JG, et al. Randomised controlled trial of efficacy of albendazole in intra-abdominal hydatid disease. Lancet 1993;342:1269.

Ruptured hydatid cyst following minimal trauma and few signs on presentation

B. Gulalp^{*}, Z. Koseoglu, N. Toprak, S. Satar, A. Sebe, Y. Gokel, G. Sakman, O. Karcioglu

Adana State Hospital, Yuregir, Adana 01330, Turkey, ^{*}corresponding author

ABSTRACT

Hydatid disease is a parasitic infection caused by Echinococcus granulosus characterised by cyst formation in any organ, although the liver is the most commonly involved. Hydatid cysts can rupture either spontaneously or following trauma. Surgical treatment can be life-saving. This paper reports the atypical presentation of a young girl admitted to the emergency department. She presented with pain on her palms due to falling down a few steps. Because of the rebound tenderness on the right upper quadrant of her abdomen on physical examination, bedside ultrasonography was performed to identify the underlying cause, and promptly revealed a 62 x 72 mm lobular cyst on the right lobe of the liver with free fluid in the subcapsular area. Shortly afterwards, urticaria developed. Fluid resuscitation, methylprednisolone and diphenylhydramine were administered intravenously. Afterwards she was taken to the operation room for unroofing, drainage and capitonage. In conclusion, primary care and emergency physicians should perform a complete physical examination on all admitted patients with vague symptoms and a high index of suspicion for a ruptured hydatid cyst, even following trivial trauma, especially in endemic regions.

KEYWORDS

Bedside ultrasonography, hydatid cyst, rupture, presentation

INTRODUCTION

Hydatid cyst is an infection of *Echinococci* and still represents a serious problem in endemic regions, especially in the Middle East, Mediterranean countries and Australia. It is a parasitic infestation caused by the larval stage of *Echinococcus granulosus* and develops by passing eggs from the excreta of infected dogs. The cyst enlarges slowly and is generally asymptomatic until it reaches a certain size, shows a spaceoccupying effect or ruptures. Rupture of cyst can occur spontaneously or during surgery as well as due to trauma. Rupture by minor trauma is very rare and can produce anaphylactic reactions and fatal anaphylaxis. We describe a patient who after minimal trauma presented to the emergency department with scant physical signs.

C A S E

A 18-year-old girl was admitted to the emergency department after falling down only a few steps from the stairs of the library, 10 to 15 minutes previously. She only complained of pain on the palms of her hands and stated that she had vomited once. On presentation, her Glasgow Coma Scale score was 15, blood pressure 110/80 mmHg, pulse rate 108 beats/min and temperature was 37 °C. Her physical examination was normal except for mild rebound tenderness on the right upper quadrant of her abdomen. White blood cell count was 18,100/mm³, eosinophilia was absent and the other laboratory tests were within normal limits. The bedside ultrasonography revealed a 62 x 72 mm lobular cyst on the right lobe of the liver and free fluid in

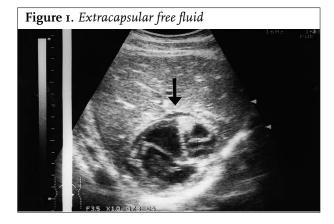

the subcapsular area (*figure 1*). Approximately 10 minutes after presentation, general urticaria developed and it was progressive. Fluid resuscitation, methylprednisolone and diphenylhydramine were administered intravenously. Meanwhile, adrenaline was prepared to administer in case she needed it. She vomited again when she was being examined for abdominal sensitivity and rebound tenderness, and the area of urticaria increased. The patient turned out to have a rupture of a hydatid cyst and she was immediately taken to the operating room by the general surgeons. Unroofing, drainage and capitonage of the cyst were performed during the operation. She was started on 10 mg/kg/day of albendazole for six months and discharged after one week without any complications or sequelae.

DISCUSSION

Hydatid cysts result from infection by the parasite *E. granulosus*, and dogs are the definitive host. It is commonly located in the liver; however, it can be found in lungs or in any organ.¹ As the cyst of the echinococcus enlarges slowly and is generally asymptomatic, hydatid cysts undergo progressive enlargement and may eventually rupture¹⁻¹⁵ or spread into the bloodstream without rupture.²

Generally, in patients admitted with complications as anaphylaxis^{1,3-7} due to rupture, the findings clearly indicate the organ involved; sudden death often occurs.^{2,8,9} However, there are no reports of ruptured hydatid cyst with an unclear presentation.

Rupture of hydatid cyst is very rare and can occur spontaneously or iatrogenically,^{3,4} following serious injuries¹⁻¹⁵ or even minor trauma as in our paper. Falls are reported to be the most common mechanism of trauma.¹⁰ Also, rupture of hydatid cysts attributed to sporting activities and blunt trauma have been reported.^{10,11} Cysts may rupture into the peritoneal or pleural cavity, into the pericardium, the bile ducts, the gastrointestinal tract or even into blood vessels.^{1,2,9-11,14,15} Although computed tomography has a sensitivity of 100% in demonstrating cyst rupture, ultrasound is more practical and inexpensive.^{1,10,13} There is generally not much time before surgery as anaphylaxis is the most frequent cause of death in cases of hydatid cyst rupture.¹

The present patient fell down only a few steps and on arrival to the emergency room was only complaining of her aching hands. If a complete physical examination had not been performed, the vague abdominal sign of an uncertain, localised, positive rebound tenderness would not have been noted until her condition deteriorated due to the ruptured cyst. The ruptured hydatid cyst was identified by ultrasound. In this way, the patient could be treated very rapidly.

In conclusion, therefore, important prerequisites for the management of ruptured hydatid cysts are a high index of suspicion on routine complete physical examination and confirmation by ultrasound as early as possible, especially in endemic areas.

REFERENCES

- Erkilic S, Ozsarac C, Kocer NE, et al. Hydatid cyst of the thyroid gland in a child. Int J Pediatr Otorhinolaryngol 2004;68:369-71.
- Erdogmus B, Yazıcı B, Akcan Y, et al. Latent fatality due to hydatid cyst rupture after a severe cough episode. Tohoku J Exp Med 2005;205:293-6.
- Kurt N, Oncel M, Gulmez S, et al. Spontaneous and traumatic intraperitoneal perforations of hepatic hydatid cysts: a case series. J Gastrointest Surg 2003;7:635-41.
- Mooraki A, Rahbar MH, Bastani B. Spontaneous systemic anaphylaxis as an unusual presentation of hydatid cyst: report of two cases. Am J Trop Med Hyg 1996;55:302-3.
- Bitton M, Kleiner-Baumgarten A, Peisser J, et al. Anaphylactic shock after traumatic rupture of a splenic echinococcal cyst. Harefuah 1992;122:226-8.
- Eval I, Zveibil F, Stamler B. Anaphylactic shock due to rupture of hepatic hydatic cyst into a pericystic blood vessel following blunt abdominal trauma. J Ped Surg 1991;26:217-8.
- Baraka A, Matossian R, Yared JP, et al. Anaphylactic reaction during hydatid surgery. Middle East J Anaesth 1980;5:505-8.
- Buyuk Y, Turan AA, Uzun I et al. Non-ruptured hydatid cyst can lead to death by spread of cyst content into bloodstream: an autopsy case. Eur J Gastroenterol Hepatol 2005;17:671-3.
- Kok AN, Yurtman T, Aydın NE. Sudden death due to ruptured hydatid cysts of the liver. J Forensic Sci 1993;38:978-80.
- Gunay K, Taviloglu K, Berber E, et al. Traumatic rupture of hydatid cysts: a 12-year experience from an endemic region. J Trauma 1999;46:164-7.
- 11. Koyuncu A, Aydin C, Turan M, et al. Traumatic pelvic hydatid cyst rupture: report of case. Ulus Travma Derg 2003;9:212-4.
- 12. Navsaria PH, Forlee MV, Nicol AJ. Traumatic rupture of a hepatic hydatid cyst. S Afr J Surg 2002;40:103-5.
- Sezgin O, Altintas E, Saritas U, et al. Hepatic Alveolar Echinococcosis: Clinical and Radiologic Features and Endoscopic Management. J Clin Gastroenterol 2005;39:160-7.
- 14. Leviav S, Weissberg D. Traumatic rupture of hydatid cysts. Can J Surg 1996;39:293-6.
- 15. Papaziogas B, Makris J, Alexandrakis A, et al. Disseminated abdominal echinococcosis as a late complication of traumatic rupture of liver echinococcal cyst. J Gastroenterol 2004;39:194-6.

Gulalp, et al. Ruptured hydatid cyst following minimal trauma.

Abdominal pain in a veterinarian with cysts in the liver

P. Chalupa^{1*}, M. Holub¹, M. Kašpar²

Departments of ¹Infectious and Tropical Diseases of the First Faculty of Medicine of Charles University in Prague, Czech Republic, ²Radiodiagnostics, University Hospital Na Bulovce, Budínova 2, CZ-180 81 Praha 8, Czech Republic, ^{*}corresponding author: tel./fax.: +420-266 082 717, e-mail: chalupap@fnb.cz

A 44-year-old male veterinarian from the Kyrgyz Republic has been living in the Czech Republic for the last 18 months. He has a history of vomiting, nausea and epigastric pain which always lasted approximately one hour. The vomiting and epigastric pain worsened, and would persist for several hours, so he was hospitalised in May 2005. Physical examination revealed stable vital signs; the abdomen was soft with mild epigastric tenderness. Liver function tests showed elevated serum values: total bilirubin 32 mmol/l (range 0-20), alanine transaminase 3.65 μ kat/l (range 0-0.8), aspartate transaminase 6.23 μ kat/l (range 0-0.65), alkaline phosphatase 2.67 μ kat/l (range 0-2.13), and γ -glutamyl transpeptidase 7.44 μ kat/l (range 0-1.1). Other laboratory investigations were C-reactive protein 4 mg/l (range 0-8), white blood cells 6.3 x 10⁶/l (range 4.0-10.0), eosinophils 0.16 (range 0.00-0.05) and S-IgE total >2000 IU/ml (range 1.0-200.0). Surgical examination ruled out any acute abdominal event.

CT scanning of the abdomen was performed (*figures 1* and 2) which showed multiple multilocular septic cystoid lesions with large calcifications in the right liver lobe and lobus quadratus, cholecystolithiasis and one cyst in the core of the left kidney.

WHAT IS YOUR DIAGNOSIS?

Is it possible to judge the diagnosis from the characteristics of the lesions?

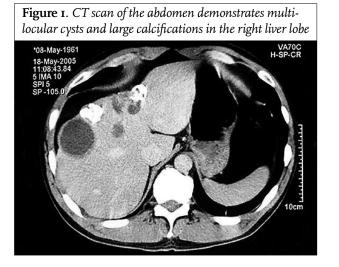

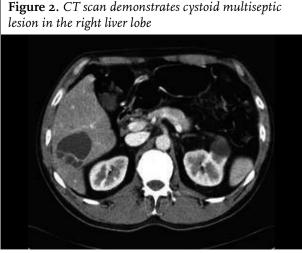

Netherlands The Journal of Medicine

ANSWER TO PHOTO QUIZ (ON PAGE 119)

ABDOMINAL PAIN IN A VETERINARIAN WITH CYSTS IN THE LIVER

DIAGNOSIS

The diagnosis is hydatid disease, with hypereosinophilia due to toxocariasis.

Hydatid disease (also known as cystic echinococcosis) is caused by the larval stage of the small tapeworm *Echinococcus granulosus*, whose primary host is the dog (particularly sheepdogs), and whose cysts mainly affect sheep. Humans are infected by the eggs that migrate from the gut to parenchymal organs, usually the liver and occasionally the lung, where they develop into cysts containing several tapeworm scolices. *E. multilocularis* tapeworm affects foxes (but can exist in dogs), and cysts are found in small rodents on which the foxes prey. This disease (alveolococcosis) is very aggressive, tumour-like and induces much more serious liver damage than cystic echinococcosis.^{1,2}

Serological examinations were performed with the following results: positive values on hydatid disease (using ELISA and confirmation with haemaglutination reaction), positive values on toxocariasis and cysticercosis (ELISA in both). The patient was treated with albendazole at a dose of 400 mg twice daily for four weeks, and this was repeated three times, with two-weekly intervals between the courses. Liver and renal function were checked during the treatment. We saw a rapid normalisation of the elevated values of aminotransferases after starting the therapy, but alkaline phosphatase and γ -glutamyl transpeptidase were still moderately elevated. High values of eosinophilia (ranging between 0.21 and 0.25) persisted after the albendazole treatment and repeatedly positive serological examinations for toxocariasis made it possible to determine the concomitant diagnosis of toxocariasis. Toxocariasis is the most common cause of asymptomatic eosinophilia.² Eosinophilia is not usually seen in patients with hydatid disease,¹ moreover the therapy with albendazole is simultaneously efficacious in the treatment of toxocariasis. We interpret the positive titres for cysticercosis as a cross-reaction with hydatid disease, because both diseases are invasive cestode infections. We performed aspiration of the hydatid cyst in the liver after the first month of therapy (*figure 3*). The hydatid cyst did not contain fluid, so we could not instil ethanol into it, but we could also avoid major surgery. It might be important to mention that ethanol infusion is contraindicated in liver cysts if there is any possibility of a connection to the biliary tree.³

The CT findings (*figures 1* and 2) are consistent with hydatid disease. Hydatid cysts at CT scanning are sharply limited and round; density is close to water (10-20 Hu) with masses in the cyst; the wall is thin. The cyst may be multilocular with internal septa representing the daughter cysts; calcifications can be present in the wall. Benign cysts are sharply, softly contoured, round or oval, with density close to that of water (10-20 Hu), with a thin wall, without internal septa, nonenhancement after administration of contrast medium intravenously. In polycystic liver disease there are multiple cysts of a low density (10-20 Hu); cysts are of different sizes, mostly up to 2 cm.

Pyogenic abscess: sharply limited, homogenous area with a density usually higher than in a benign cyst but lower than in a solid tumour (30-40 Hu), nonenhancement after administration of a contrast medium intravenously but a ring of tissue can be saturated on the periphery of the cavity more than in healthy tissue. A similar picture may be found also in solid, necrotic tumours.

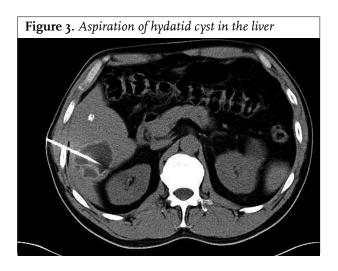

Netherlands The Journal of Medicine

Amoebic abscess: sharply limited, homogenous area with a density usually higher than a benign cyst but lower than a solid tumour (30-40 Hu). Saturation is not visible, even after administration of the contrast substance intravenously; however, the ring on the periphery of the cavity can be saturated. This saturation can be higher than the density of surrounding healthy tissue. A similar finding can occur in necrotic tumours.

Mycotic abscess: multiple, small, round lesions of low density, some lesions can have centrally increased density. The characteristic 'honeycomb' appearance on computed tomography scans was described recently in patients with *Burkholderia pseudomallei* liver abscesses.⁴

REFERENCES

- 1. Infections of the Liver. In: Bannister BA, Begg NT, Gillespie SH, eds. Infectious diseases, 2nd ed, Oxford : Blackwell Science, 2000:191-214.
- Charles H. King: Cestodes (Tapeworms). Theodore E. Nash (Visceral Larva Migrans and Other Unusual Helminth Infections). In: Mandell, Douglas, and Bennett's, eds. Principles and Practice of Infectious Diseases, 6th ed, Vol 2. Philadelphia:Elsevir Churchill Livingstone, 2005;3285-93 and 3293-5.
- 3. Mackowiak PA, Lockwood TE, Jones SR, Thal ER, Smith JW. Pseudocholelithiasis in an elderly man with calcified hydatid cysts. Am J Med 1976; 60:707-10.
- Apisarnthanarak A, Apisarnthanarak P, Mundy LM. Computed Tomography Characteristics of Burkholderia pseudomallei Liver Abscess. Clin Infect Dis 2006; 42:989-93.

The Journal of Medicine

ABOUT THE COVER

Monstera Deliciosa

Caroline Koenders



The technique used for this month's cover is called photopolymer intaglio. The artists creates an image on transparent material, referred to as the positive. This positive is then placed together with a photopolymer plate in an exposure unit to ultraviolet light for a special amount of time. After developing, it

can be treated and printed the same way as an etching. The image of this print is based on a photo taken of a leave from the plant Monstera Deliciosa. It is a recent work from a serial of botanical prints. This theme, like stones, shells and seeds, inspires the artist to work on for several years now. More work can be seen on her website:_www.caroline. koenders.exto.nl.

A very limited edition (8) or the original print (size $50 \times 65 \text{ cm}$) is available at the price of

€ 200 at Galerie Unita, Rijksstraatweg 109, 6573 CK Beek-Ubbergen, the Netherlands, e-mail: galerie-unita@planet.nl or on our website: www.galerie-unita.com.

MONTHLY NJM ONLINE HITLIST

The table lists online hits for all articles published in the December issue of the Netherlands Journal of Medicine, 2006. This is based on analysis of our user log file on 6 February 2007.

Article	Hits
EDITORIALS	
Thalidomide, treat with caution!	132
The Netherlands Journal of Medicine's hitlist: which 2004 paper was best cited?	136
REVIEWS	
SWAB guidelines for antimicrobial therapy of acute infectious diarrhoea	167
From Trousseau to angiogenesis: the link between the haemostatic system and cancer	140
ORIGINAL ARTICLES	
Application of guidelines on preoperative antibiotic prophylaxis in León, Nicaragua	197
The safety of electroconvulsive therapy in patients with asthma	123
CASE REPORTS	
Successful treatment of myelodysplastic syndrome-induced pyoderma gangrenosum	140
Thalidomide as treatment for digestive tract angiodysplasias	156
PHOTO QUIZ	
Right subclavian vein cannulation?	135
NOTE	
The blue rubber bleb nevus syndrome co-existing with celiac disease	179
Total	1505

Aims and scope

The Netherlands Journal of Medicine publishes papers in all relevant fields of internal medicine. In addition to reports of original clinical and experimental studies, reviews on topics of interest or importance, case reports, book reviews and letters to the editor are welcomed.

Manuscripts

Manuscripts submitted to the Journal should report original research not previously published or being considered for publication elsewhere. Submission of a manuscript to this Journal gives the publisher the right to publish the paper if it is accepted. Manuscripts may be edited to improve clarity and expression.

Language

The language of the Journal is English. English idiom and spelling is used in accordance with the Oxford dictionary. Thus: Centre and not Center, Tumour and not Tumor, Haematology and not Hematology.

Submission

All submissions to the *Netherlands Journal of Medicine* should be submitted online through Manuscript Central at http:// mc.manuscriptcentral.com/nethjmed. Authors should create an account and follow the instructions. If you are unable to submit through Manuscript Central contact the editorial office at g.derksen@aig.umcn.nl, tel.: +31 (0)24-361 04 59 or fax: +31 (0) 24-354 17 34.

Preparation of manuscripts

Type all pages with double spacing and wide margins on one side of the paper. To facilitate the reviewing process, number the lines in the margin and the pages.

Subheadings should not exceed 55 characters, including spaces.

Abbreviations: Measurements should be abbreviated according to SI units. All other abbreviations or acronyms should be defined on the first appearance in the text. Use a capital letter for generic names of substances and materials.

A *Covering letter* should accompany the manuscript, identifying the corresponding person (with the address, telephone number, fax number and e-mail address). Conflicts of interest, commercial affiliations, consultations, stock or equity interests should be specified. In the letter one to three sentences should be dedicated to what this study adds. The letter should make it clear that the final manuscript has been seen and approved by all authors. All authors should sign the letter. The letter should either be submitted through http://mc.manuscriptcentral.com/nethjmed or faxed to the editorial office (+31 (0)24-354 17 34).

Divide the manuscript into the following sections: Title page, Abstract, Keywords, Introduction, Materials and methods, Results, Discussion, Acknowledgements, References, Tables and Figures with Legends.

The *Title page* should include authors' names, degrees, academic addresses, correspondence address, including telephone number, fax number, e-mail address and grant support. Also the contribution of each author should be specified.

The title should be informative and not exceed 90 characters, including spaces. Avoid use of extraneous words such as 'study', 'investigation' as well as priority claims (new, novel, first). Give a running title of less than 50 characters. If data from the manuscript have been presented at a meeting, list the name, date and location of the meeting and reference and previously published abstracts in the bibliography. Give a word count (including references, excluding tables and legends) at the bottom of this page.

The *Abstract*, not exceeding 250 words, should be written in a structured manner and with particular care. In original articles, the Abstract should consist of the following paragraphs: Background, Methods, Results and Conclusion. They should briefly describe the problem being addressed in the study, how the study was performed and which measurements were carried out, the most relevant results, and what the authors conclude from the results.

Keywords: Include three to five keywords.

The *Introduction* should be brief and set out the purposes for which the study has been performed.

The *Materials and methods* should be sufficiently detailed so that readers and reviewers can understand precisely what has been done without studying the references directly. The description may be abbreviated when wellaccepted techniques are used.

The *Results* should be presented precisely, without discussion.

The *Discussion* should directly relate to the study being reported. Do not include a general review of the topic, but discuss the pertinent literature.

Acknowledgement: All funding sources should be credited here. Also a statement of conflicts of interest should be mentioned.

References should be numbered consecutively as they appear in the text (after the punctuation and in square brackets). Type the reference list with double spacing on a separate page. References should be in the language they are published in, conform the 'Vancouver' style for biomedical journals (N Engl J Med 1991;324:424-8).

Journal abbreviations should conform to the style used in the Cumulated Index Medicus. Examples:

- Smilde TJ, van Wissen S, Wollersheim H, Kastelein JJP, Stalenhoef AFH. Genetic and metabolic factors predicting risk of cardiovascular disease in familial hypercholesterolemia. Neth J Med 2001;59:184-95.
- Kaplan NM. Clinical Hypertension. 7th ed. Baltimore: Williams & Wilkins; 1998.
- Powell LW, Isselbacher KJ. Hemochromatosis. In: Braunwald E, Fauci AS, Kasper DL, et al., editors. Harrison's Principles of Internal Medicine. 15th edition. New York: McGraw-Hill; 2001. p. 2257-61.

Please note that all authors should be listed when six or less; when seven or more, list only the first three and add et al. Do not include references to personal communications, unpublished data or manuscripts either 'in preparation' or 'submitted for publication'. If essential, such material may be incorporated into the appropriate place in the text. Recheck references in the text against the reference list after your manuscript has been revised.

The use of bibliographic software programmes that are designed to generate reference lists such as Reference Manager[®] or Endnote[®] is highly encouraged. Authors can use the predefined output 'Vancouver' style from these programmes.

Tables should be typed with double spacing each on a separate page, numbered consecutively with Arabic numerals, and should contain only horizontal lines. Provide a short descriptive heading above each table with footnotes and/or explanation underneath.

Figures must be suitable for high-quality reproduction (>300 DPI). Submit line drawings made in Word or other computer programmes but not in a PowerPoint file. Colour figures are occasionally possible and will be charged to the authors.

Legends for figures should be typed, with double spacing, on a separate page.

Case reports

Case reports containing concise reports on original work will be considered for publication. Case reports which are relevant for understanding the pathophysiology or clinical presentation of disease may also be accepted under this heading. Selection of case reports will be based on criteria as outlined in a special report by the editors (Drenth et al. The case for case reports in the Netherlands Journal of Medicine. Neth J Med 2006;64(7):262-4). We advise potential authors to take notice of the instructions in this report. Articles published in this section should be no longer than 1000 words, and supplied with a summary of about 60 words, preferably no more than two figures and/or tables, and no more than 15 references.

Mini reviews

Mini reviews are concise notes that bring the reader up to date with the recent developments in the field under discussion. The review article should mention any previous important reviews in the field and contain a comprehensive discussion starting with the general background of the field. It should then go on to discuss the salient features of recent developments. The authors should avoid presenting material which has already been published in a previous review. The manuscript should be divided as follows: title page, abstract and main text. The text may be subdivided further according to the areas to be discussed. The text should not exceed 2500 words.

Letters to the editor (correspondence)

Letters to the editor will be considered by the editorial board. Letters should be no more than 400 words. Please use SI units for measurements and provide the references conform the Vancouver style (N Engl J Med 1991;324:424-8). No more than one figure is allowed. For letters referring to articles previously published in the Journal, the referred article should be quoted in the list of references.

Photo quiz

A photo quiz should not exceed 500 words and include no more than two figures and four references conform the Vancouver style. Abbreviations of measurements should be quoted in SI units.

Book reviews

The editorial board will consider articles reviewing books.

Reviewing process

After external and editorial review of the manuscript the authors will be informed about acceptance, rejection or revision. We require revision as stated in our letter.

Proofs

Proofs will be sent to the authors to be carefully checked for printer's errors. Changes or additions to the edited manuscript cannot be allowed at this stage. Corrected proofs should be returned to the editorial office within two days of receipt.

Offprints

These are not available. The first author receives a sample copy of the Journal with the published article.