A tender erythematous facial plaque

D.B. Bhanja*, A. Sil, A. Panigrahi

Department of Dermatology, Venereology, and Leprosy, R.G. Kar Medical College, Kolkata, India. *Corresponding author: dibyendubhanja0901@gmail.com

Figure 1. A well-demarcated, tender, erythematous and anaesthetic plaque with polycyclic margin over left side of face. A cord-like thickened, greater auricular nerve over left side of neck was visible (black arrow).

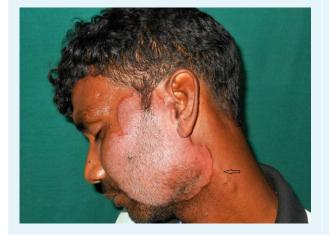

Figure 2. Histopathological examination of the skin biopsy showed epithelioid granulomas (black arrow) arranged in a curvilinear pattern along the neurovascular bundle.

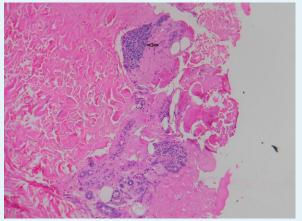

CASE REPORT

A 26-year-old gentleman presented with a 3-month history of red-coloured rash over his face. The patient was treated with topical corticosteroid as a case of eczema, before presenting to us. He also complained of fever and joint paint in the preceding one month. Examination revealed a well-demarcated, tender, erythematous, and anaesthetic plaque with a polycyclic margin over the left side of his face. A cord-like, thickened, and tender greater auricular nerve over the left side of his neck was noted (figure 1). A thickened and tender ulnar nerve was documented on his left arm. Laboratory examination was notable for increased erythrocyte sedimentation rate (25 mm/hr, reference range o-15 mm/ hr). Histopathological examination of the erythematous margin revealed epithelioid granulomas arranged in a curvilinear pattern along the neurovascular bundle (figure 2). Fite-Faraco staining was negative.

WHAT IS YOUR DIAGNOSIS?

See page 209 for the answer to this photo quiz.

© MacChain. All rights reserved.