'Khatatonia' – cathinone-induced hypertensive encephalopathy

P. Bede^{1,2}, N. El-Kininy², F. O'Hara², P. Menon², E. Finegan^{1,2}, D. Healy²

¹Quantitative Neuroimaging Group, Academic Unit of Neurology, Trinity College Dublin, Ireland, ²Department of Neurology, Beaumont, Dublin, Ireland, *corresponding author: email: pbede@tcd.ie

ABSTRACT

Khat consumption is an under-recognised cause of hypertensive encephalopathy and intraparenchymal brain haemorrhage. We report the radiological findings of extensive periventricular, subcortical and brain stem white matter pathology of a patient who had consumed excessive amounts of Khat. The Khat plant contains cathinone, an amphetamine-like alkaloid which has been associated with chronic hypertensive end-organ damage, but is seldom considered a cause of cerebrovascular events in northern Europe.

KEYWORDS

Neuroimaging, intracerebral haemorrhage, clinical neurology, MRI, toxicology, stroke

INTRODUCTION

The ethnicity of a patient and cultural factors are rarely the key to the diagnosis in acute neurology. While certain metabolic disorders are associated with ethnic groups, rare neurodegenerative disorders are linked to relatively isolated communities, and multiple sclerosis is associated with geographic latitude, the cultural background of a patient is seldom helpful in neurological emergencies. Haemochromatosis, cystic fibrosis, coeliac disease, and multiple sclerosis are relatively common in Ireland, and many of these conditions have a strikingly low incidence in East-Africa and in the Middle-East. Thalassaemia, Bechet's disease, and sickle-cell anaemia on the other hand have a low incidence on the island of Ireland. Routine screening in Irish emergency departments reflects the commonest presentations and toxicology tests typically include amphetamines, opiates, paracetamol, benzodiazepines,

What was known on this topic?

Khat (Catha edulis) consumption has been associated with hypertension, hypertensive crisis, acute psychiatric presentations and cardiovascular events.

What does this add?

Khat is rarely implicated in acute neurological and neurovascular emergencies in Europe and is not routinely tested for in toxicological screening. We describe a case of a critically ill patient, who was admitted to a neurological intensive care unit with the constellation of extensive periventricular white matter pathology, chronic hypertensive retinopathy and nephropathy. We describe his initial neuroradiological findings, emergency management and discuss differential diagnoses.

tricyclic antidepressants, cannabis, and alcohol. Serum and urine toxicology tests are routinely performed in first seizures, unexplained behavioural disturbances, patients with previous self-harm and in other vulnerable patient cohorts. While neurologists worldwide take pride in the fast integration of subtle clinical findings and radiological cues, cultural factors are often overlooked. We present the case of a critically ill young man from Somalia whose radiological presentation was initially a conundrum.

CASE REPORT

A 45-year-old right-handed Somalian man with a background of hypertension and chronic kidney disease, was brought to the hospital with agitation, confusion and severe headaches. His Glasgow Coma Scale score was initially 15/15 and his blood pressure was 220/130 mmHg. Shortly after arrival, he developed a left

© Van Zuiden Communications B.V. All rights reserved.

hemiparesis, then a cluster of seizures. He was intubated and computed tomography of the brain revealed a large right temporo-parietal intraparenchymal haematoma with intraventricular extension, a small left parietal haematoma, and hydrocephalus. Four-vessel digital subtraction angiography did not identify aneurysms or arteriovenous malformations, but was suggestive of focal pericallosal artery constriction, without definite evidence of vasoconstriction or beading of any other arteries. A left external ventricular drain was inserted and the neurology service was consulted. The patient was first assessed while ventilated and on propofol sedation. His blood pressure remained 190/100 mmHg despite aggressive antihypertensive therapy, his fundoscopy showed evidence of grade III hypertensive retinopathy. He was hyperreflexic in all four limbs and had absent corneal and vestibuloocular reflexes.

His urgent MRI brain scan revealed confluent pontine, mesencephalic, thalamic and periventricular white matter

hyperintensities on FLAIR and T2-weighted brain imaging in addition to the right temporo-parietal haemorrhage (*figure 1*). Based on the MRI findings, the differential diagnosis included hypertensive encephalopathy, posterior reversible encephalopathy syndrome (PRES), acute toxic leukoencephalopathy, vasculitis and infective aetiologies, including fungal and flavivirus infections.

The patient's renal profile revealed a creatinine of $393 \mu mol/l$ and urea of 23.3 mmol/l. The 24-hour urinary catecholamine and metanephrine levels were normal and blood film and haematological screens showed no evidence of thrombocytopenic purpura, haemolytic-uraemic syndrome, disseminated intravascular coagulation or microangiopathic haemolytic anaemia. While serum and urine toxicology were negative for amphetamines and cocaine metabolites, the constellation of chronic hypertensive end-organ damage and the acute hypertensive crisis led to the suspicion that the patient may have consumed Khat.

Figure 1. FLAIR and T2-weighted brain imaging shows confluent pontine, mesencephalic, thalamic and periventricular white matter hyperintensities as well as a right temporo-parietal haemorrhage with mass effect. A left anterior external ventricular drain is in situ. The differential diagnosis included hypertensive encephalopathy, PRES, acute toxic leukoencephalopathy, vasculitis and infective aetiologies

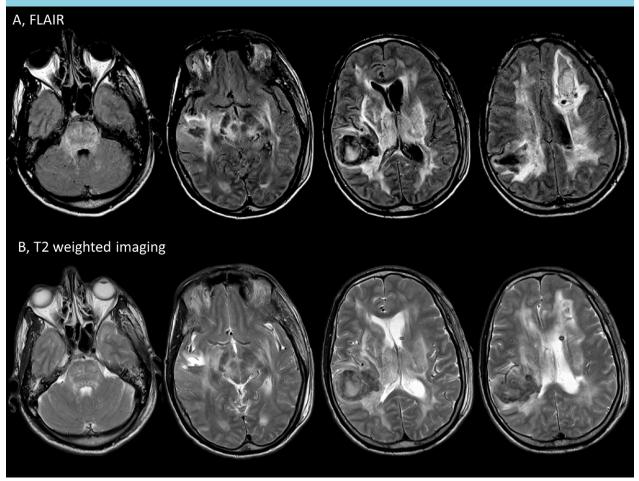

Bede et al. Cathinone-induced hypertensive encephalopathy.

DISCUSSION

The leaves of the Khat plant (Catha edulis) contain cathinone, an amphetamine-like alkaloid. Chewing of Khat is uncommon in Ireland, but has a long tradition in Yemen, Ethiopia, Sudan and Somalia. It has been widely used since the 7th century and its cultivation in the region predates coffee production.¹ It has been associated with chronic hypertension,² acute hypertensive crisis,³ psychiatric,⁴⁺⁶ cardiac^{1,7} and cerebrovascular events.^{8,9} Our suspicion was corroborated by family members and neighbours who confirmed that the patient had been consuming copious amounts of Khat prior to his admission.

While our patient has survived the acute phase, he acquired considerable long-term deficits. Despite intensive multidisciplinary neurorehabilitation efforts, he has only made limited functional gains. Sadly, he remains essentially non-verbal and unable to mobilise independently. From a radiological perspective, the acute haemorrhages showed gradual resolution, but gliotic changes ensued. The extensive periventricular white matter changes showed only partial improvement.

The case showcases a relatively rare cause of toxic leukoencephalopathy. In our view, it also highlights how cultural factors and meticulous history taking may be the key to explaining seemingly disparate clinical cues.

DISCLOSURES

Dr Bede is supported by the Health Research Board (HRB-Ireland; HRB EIA-2017-019), the Irish Institute of Clinical Neuroscience IICN – Novartis Ireland Research Grant, and the Iris O'Brien Foundation. The other authors have no disclosures to report.

R E F E R E N C E S

- 1. El-Menyar A, Mekkodathil A, Al-Thani H, Al-Motarreb A. Khat use: history and heart failure. Oman Med J. 2015;30:77-82.
- Getahun W, Gedif T, Tesfaye F. Regular Khat (Catha edulis) chewing is associated with elevated diastolic blood pressure among adults in Butajira, Ethiopia: a comparative study. BMC Public Health. 2010;10:390.
- Wabe NT. Chemistry, pharmacology, and toxicology of khat (catha edulis forsk): a review. Addict Health. 2011;3:137-49.
- 4. Giannini AJ, Castellani S. A manic-like psychosis due to khat (Catha edulis Forsk.). J Toxicol Clin Toxicol. 1982;19:455-9.
- Brenneisen R, Fisch HU, Koelbing U, Geisshusler S, Kalix P. Amphetamine-like effects in humans of the khat alkaloid cathinone. Br J Clin Pharmacol. 1990;30:825-8.
- 6. Desai SD, Mehta MM. An unusual cause of headache in a medical tourist. J Fam Med Primary Care. 2015;4:142-4.
- Paratz ED, Mariani J, MacIsaac AI. First reported case of khat cardiomyopathy and malignant hypertension in Australia. Intern Med J. 2016;46:1455-6.
- Tuladhar AM, Boogaarts HD, de Leeuw FE, van Dijk E. Reversible cerebral vasoconstriction syndrome after chewing khat leaves. Cerebrovasc Dis. 2013;36:158-9.
- Vanwalleghem IE, Vanwalleghem PW, De Bleecker JL. Khat chewing can cause stroke. Cerebrovasc Dis. 2006;22:198-200.

Bede et al. Cathinone-induced hypertensive encephalopathy.