Complete remission of severe idiopathic cold urticaria on interleukin-1 receptor antagonist (anakinra)

E.J. Bodar^{1,2}, A. Simon^{1,2}, M. de Visser³, J.W.M. van der Meer^{1,2*}

¹Department of Medicine and ²Nijmegen Institute for Infection, Inflammation, and Immunity (N4i), Radboud University Nijmegen Medical Centre, Nijmegen, the Netherlands, ³Department of Neurology, Academic Medical Centre, Amsterdam, the Netherlands, ^{*}corresponding author: tel.: +31 (0)24-361 88 19, fax : +31 (0)24-354 17 34, e-mail: j.vandermeer@aig.umcn.nl

ABSTRACT

A 62-year-old patient had suffered from severe cold intolerance with an urticarial rash and oropharyngeal angio-oedema upon cold exposure since early childhood. This could be provoked by the ice cube test and by exposure in a cold room. Her family history was negative, and she did not carry any mutations in the *NRLP3* gene. Treatment with IL-1 receptor antagonist anakinra resulted in complete resolution of these symptoms, with a radical beneficial change in her quality of life. In recent years this patient had developed progressive neurological symptoms leading to a diagnosis of amyotrophic lateral sclerosis (ALS), which seems unrelated to the idiopathic cold urticaria. The neurological symptoms did not respond to anakinra treatment and were eventually fatal.

Conclusion: We describe the first case of IL-1RA treatment in idiopathic cold urticaria with good response. Anakinra had no effect on the progression of her symptoms of ALS.

KEYWORDS

Amyotrophic lateral sclerosis, interleukin-1, interleukin 1 receptor antagonist protein, urticaria

INTRODUCTION

Cold urticaria/urticaria-like syndromes are rare disorders, characterised by intolerance to cold. Upon cold exposure, patients develop an urticarial rash, which is described as itchy or burning, often accompanied by fever and chills, recurrent arthralgia, and conjunctivitis.¹ Acquired cold urticaria can be idiopathic or secondary to e.g. cryoglobulinaemia or infectious diseases.

A hereditary form, familial cold autoinflammatory syndrome (FCAS, previously known as familial cold urticaria), is caused by mutations in the gene for cryopyrin (syn., NLRP3, NALP3, PYPAFI).² Cryopyrin forms part of an inflammasome, a protein complex crucial in the activation of interleukin-I β (IL-I β).³ Inhibition of IL-I β signalling by recombinant interleukin-I receptor antagonist (rIL-IRA, anakinra) is an effective treatment of FCAS.⁴

There are no data available on response to anakinra in acquired or idiopathic cold urticaria. Most patients respond to oral antihistamine treatment but this is often a partial response and avoidance of cold exposure can be greatly disabling.⁵

Recently, we saw a patient with severe sporadic cold urticaria, in whom we evaluated the effect of anakinra treatment. This patient also developed neurological symptoms.

CASE REPORT

A 62-year-old Caucasian woman suffered from severe cold intolerance with an urticarial rash and oropharyngeal angio-oedema upon cold exposure since early childhood. She had never been able to go out in the snow, go ice skating or drink cold drinks in the summer. Even at ambient temperatures slightly lower than 20°C she was at risk of developing symptoms. Family history was negative. Physical examination at that time showed an increased breathing frequency of 18/min and an urticarial rash on her arms

© Van Zuiden Communications B.V. All rights reserved.

that lasted for 30 minutes. The ice cube test (application of ice cube to patient's forearm for five minutes) resulted in a localised urticarial rash after three minutes, still visible 24 hours later (*figure 1*). Exposure to generalised cold in a cold room (4°C, with only regular indoor clothing) was only tolerated for five minutes; this caused general malaise with difficulties in swallowing and dyspnoea. Symptoms were not accompanied by an acute phase response.

In the past she had been investigated by several physicians, and no evidence for an underlying disease (e.g., infection, cryoglobulinaemia) was found. Hence and because of the life-long history, the diagnosis of idiopathic cold urticaria had been made. We sequenced the *CIAS1* gene, the causative gene in FCAS which encodes for cryopyrin, but no mutations were found. Previous treatment by oral antihistamines and steroids had been ineffective.

In the year before presentation, she had gradually developed neurological symptoms, which consisted chiefly of difficulties with speech and swallowing. On examination there was pseudobulbar dysarthria, slight right-sided anterior tibial weakness, elevated arm reflexes and knee jerks, subclonic Achilles tendon jerks and plantar responses in extensor. Extensive ancillary investigations yielded a tentative diagnosis of primary lateral sclerosis.

We studied cytokine production by peripheral blood mononuclear cells (PBMCs). Cells isolated from the patient and two healthy volunteers were stimulated for 24 hours at 37°C with lipopolysaccharide (LPS); supernatant concentrations of IL-1 β , TNF α and IL-10 were measured by ELISA. This revealed no increased cytokine production by patient cells; rather, a trend towards less IL-1 β production (*figure 2*). Incubation of the cells at a lower temperature (20°C) blocked cytokine production almost completely in both volunteers and patient. There was also no difference in cytokine production by patient cells isolated while symptomatic or symptom-free (data not shown). Serum IL-1 α and IL-1 β concentrations were not increased.

Figure 1. Patient's right forearm, 24 hours after five-minute ice cube application, still showing a localised urticarial rash

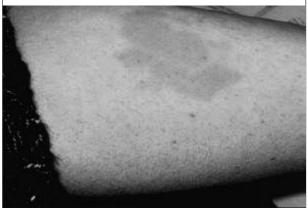

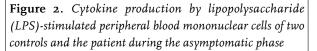

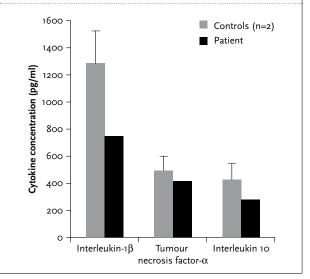

We decided to treat the patient with anakinra because of the severe, debilitating, cold urticaria, which clinically resembled FCAS. Anakinra treatment 100 mg subcutaneously a day had an immediate effect on the cold tolerance. After two doses, she was able to tolerate cold exposure in the cold room for at least 15 minutes (as long as the investigator, EB), without symptoms. The ice cube test did not lead to an urticarial rash (*table 1*). She was able to drink cold drinks without any symptoms. There was an impressive improvement in general well-being and activity. During follow-up of more than two years on daily anakinra, there was no recurrence of the cold urticaria and cold intolerance.

However, the response of the neurological symptoms was only subjective and temporary. After three weeks of anakinra treatment the patient reported greatly improved swallowing and greater speech facility, but speech analysis did not reveal a clear improvement. Over the ensuing months the neurological signs progressed and electromyographic examination showed signs of spontaneous muscle fibre activity and reinnervation in the thoracic and lumbosacral regions consistent with a diagnosis of ALS. The last examination in June 2008 showed nearly complete loss of the motor ability that enables speech, dropped head, inability to cough voluntarily, generalised weakness of the legs and she admitted to suffering from forced yawning. We decided to try a series of intravenous anakinra 300 mg infusions, but this did not result in any neurological improvement after ten injections. The side effects of anakinra were limited to transient skin lesions at the injection site during the first month; the high dose of intravenous anakinra was well tolerated. The patient recently died from complications of her neurological disease.

Bodar, et al. Cold urticaria in remission on anakinra

l	Table	Ι.	Patient	characteristics	with	and	without
l	anakir	ıra	treatmen	t			

Condition	Untreated	Anakinra 100 mg/day			
CRP (mg/l)	<5	<5			
Ice cube test	Localised urticarial rash	Asymptomatic			
Cold room 4°C	Urticarial rash, dyspnoea	Asymptomatic			
Outside tempera- ture <20°C	Urticarial rash, dyspnoea	Asymptomatic			
Cold drinks	Angio-oedema	Asymptomatic			

DISCUSSION

We describe a patient with idiopathic lifelong cold intolerance with urticaria, who had a remarkable response to the interleukin-I antagonist anakinra, which enabled her to restore her social life. Treatment of sporadic or idiopathic cold urticaria with anakinra has not been reported before, perhaps because many patients can be managed with antihistaminic drugs and occasional steroids.^{5,6} However, in a severe case like this, anakinra seems to be a beneficial treatment with relatively few side effects. It was recently pointed out that the quality of life is severely hampered in patients with FCAS;⁷ the severe cold intolerance in our patient had a similar impact.

From the effect of selective IL-I inhibition, as is established by anakinra, it can be inferred that the symptoms in our patient were mediated by interleukin-I. This is, however, not mirrored by the cytokine studies, which did not demonstrate any increased serum concentrations of IL-1β and IL-10, and no significant differences in production of cytokines (IL-1 β , TNF α and IL-10) between patient and controls (figure 2). Interestingly, the IL-1 β production by the cells of the patient tended to be lower than that of the controls, where one might have expected higher production. It is not an unusual observation, however, that mononuclear cells from blood do not show relevant cytokine changes, even in clinical situations that are assumed to be cytokine driven (e.g., rheumatoid arthritis, familial Mediterranean fever, and infections such as typhoid fever.)8-10

The combination of cold urticaria and neurological symptoms is found in the two other clinical syndromes that form part of the spectrum of cryopyrin-associated periodic syndromes (CAPS): in Muckle-Wells syndrome, sensorineuronal hearing loss can develop, and in CINCA/ NOMID (abbreviations for chronic infantile neurological cutaneous and articular syndrome or neonatal-onset multisystem inflammatory disease, two names for the same disease), there is often severe neurological involvement which can include chronic meningitis (headache, seizures and spasticity of the lower extremities), cerebral atrophy, and sensorineuronal hearing loss.^{11,12} These neurological complications also respond, at least partially, to anakinra treatment.¹³ Our patient had neither a positive family history nor a CIASI gene mutation, but in about a third of patients who receive a clinical diagnosis of CINCA/NOMID no gene mutation can be found, and they still respond to anakinra.¹⁰ However, the neurological phenotype of our patient did not closely resemble that of CINCA/NOMID, and there was no objective improvement or reversal of the gradual deterioration on anakinra treatment, even in a higher intravenous dose.

In the end, a definite, concomitant diagnosis of ALS was reached. We are not aware of any connection between urticaria and ALS. There have been a number of studies, mostly in mouse models of ALS, pointing to a role for IL- $I\beta$ and caspase-I, the converting enzyme necessary for activation of pro-IL- $I\beta$ in the pathogenesis of ALS.¹⁴⁻¹⁸ Inhibition of caspase-I, either by pharmacological means¹⁶ or by crossing the ALS mouse with a mouse with a dominant negative form of caspase-I expressed in neuronal tissue,¹⁸ had a positive effect on morbidity and mortality. We saw no improvement in our patient despite a high intravenous dose of anakinra. It can be argued that the drug is rapidly cleared from the body and may not reach adequate concentrations at the level of the central nervous system.

Anakinra has been found to be effective in a number of autoinflammatory syndromes in recent years, including familial Mediterranean fever (FMF),¹⁹ Schnitzler syndrome,²⁰ hyper-IgD syndrome (HIDS),^{21,22} and TNF-receptor associated periodic syndrome.²³

In conclusion, this patient with severe idiopathic cold intolerance and urticaria unequivocally responded to IL-IRA, and daily injections gave her a normalised social life. The patient showed progressive neurological deterioration which turned out to be ALS, which did not respond to anakinra treatment.

REFERENCES

- Wanderer AA, Hoffman HM. The spectrum of acquired and familial cold-induced urticaria/urticaria-like syndromes. Immunol Allergy Clin North Am. 2004;24:259-86.
- Hoffman HM, Mueller JL, Broide DH, Wanderer AA, Kolodner RD. Mutation of a new gene encoding a putative pyrin-like protein causes familial cold autoinflammatory syndrome and Muckle-Wells syndrome. Nat Genet. 2001;29:301-5.
- Drenth JP, van der Meer JW. The inflammasome--a linebacker of innate defense. N Engl J Med. 2006;355:730-2.
- Hoffman HM, Rosengren S, Boyle DL, et al. Prevention of cold-associated acute inflammation in familial cold autoinflammatory syndrome by interleukin-1 receptor antagonist. Lancet. 2004;364:1779-85.
- Siebenhaar F, Weller K, Mlynek A, et al. Acquired cold urticaria: clinical picture and update on diagnosis and treatment. Clin Exp Dermatol. 2007;32:241-5.

Bodar, et al. Cold urticaria in remission on anakinra.

Netherlands The Journal of Medicine

- 6. La Shell MS, Tankersley MS, Kobayashi M. Cold urticaria: a case report and review of the literature. Cutis. 2005;76:257-60.
- Stych B, Dobrovolny D. Familial cold auto-inflammatory syndrome (FCAS): characterization of symptomatology and impact on patients' lives. Curr Med Res Opin. 2008;24:1577-82.
- Hawkins PN, Lachmann HJ, Aganna E, McDermott MF. Spectrum of clinical features in Muckle-Wells syndrome and response to anakinra. Arthritis Rheum. 2004;50:607-12.
- Rozenbaum M, Scharf Y, Katz R, Pollack S. Interleukin-1 and interleukin-2 production by peripheral blood mononuclear cells of patients with rheumatoid arthritis. Isr J Med Sci. 1989;25:372-6.
- Rozenbaum M, Katz R, Rozner I, Pollack S. Decreased interleukin 1 activity released from circulating monocytes of patients with familial Mediterranean fever during in vitro stimulation by lipopolysaccharide. J Rheumatol. 1992;19:416-8.
- Keuter M, Dharmana E, Gasem MH et al. Patterns of proinflammatory cytokines and inhibitors during typhoid fever. J Infect Dis. 1994;169:1306-11.
- Prieur AM, Griscelli C, Lampert F et al. A chronic, infantile, neurological, cutaneous and articular (CINCA) syndrome. A specific entity analysed in 30 patients. Scand J Rheumatol Suppl. 1987;66:57-68.
- Goldbach-Mansky R, Dailey NJ, Canna SW, et al. Neonatal-onset multisystem inflammatory disease responsive to interleukin-1beta inhibition. N Engl J Med. 2006;355:581-92.
- Kang SJ, Sanchez I, Jing N, Yuan J. Dissociation between neurodegeneration and caspase-11-mediated activation of caspase-1 and caspase-3 in a mouse model of amyotrophic lateral sclerosis. J Neurosci. 2003;23:5455-60.

- Ilzecka J, Stelmasiak Z, Dobosz B. Interleukin-ibeta converting enzyme/Caspase-1 (ICE/Caspase-1) and soluble APO-1/Fas/CD 95 receptor in amyotrophic lateral sclerosis patients. Acta Neurol Scand. 2001;103:255-8.
- Li M, Ona VO, Guegan C, et al. Functional role of caspase-1 and caspase-3 in an ALS transgenic mouse model. Science. 2000;288:335-9.
- Pasinelli P, Borchelt DR, Houseweart MK, Cleveland DW, Brown RH Jr. Caspase-1 is activated in neural cells and tissue with amyotrophic lateral sclerosis-associated mutations in copper-zinc superoxide dismutase. Proc Natl Acad Sci USA. 1998;95:15763-8.
- Friedlander RM, Brown RH, Gagliardini V, Wang J, Yuan J. Inhibition of ICE slows ALS in mice. Nature. 1997;388:31.
- Mitroulis I, Papadopoulos VP, Konstantinidis T, Ritis K. Anakinra suppresses familial Mediterranean fever crises in a colchicine-resistant patient. Neth J Med. 2008;66:489-91.
- de Koning HD, Bodar EJ, Simon A, van der Hilst JC, Netea MG, van der Meer JW. Beneficial response to anakinra and thalidomide in Schnitzler's syndrome. Ann Rheum Dis. 2006;65:542-4.
- Bodar EJ, van der Hilst JC, Drenth JP, van der Meer JW, Simon A. Effect of etanercept and anakinra on inflammatory attacks in the hyper-IgD syndrome: introducing a vaccination provocation model. Neth J Med. 2005;63:260-4.
- Cailliez M, Garaix F, Rousset-Rouvière C, et al. Anakinra is safe and effective in controlling hyperimmunoglobulinaemia D syndromeassociated febrile crisis. J Inherit Metab Dis. 2006;29:763.
- 23. Simon A, Bodar EJ, van der Hilst JC, et al. Beneficial response to interleukin 1 receptor antagonist in traps. Am J Med. 2004;117:208-10.

Bodar, et al. Cold urticaria in remission on anakinra.